



Monaldi Archives for Chest Disease

eISSN 2532-5264

<https://www.monaldi-archives.org/>

Publisher's Disclaimer. E-publishing ahead of print is increasingly important for the rapid dissemination of science. The **Early Access** service lets users access peer-reviewed articles well before print / regular issue publication, significantly reducing the time it takes for critical findings to reach the research community. These articles are searchable and citable by their DOI (Digital Object Identifier).

The **Monaldi Archives for Chest Disease** is, therefore, e-publishing PDF files of an early version of manuscripts that have undergone a regular peer review and have been accepted for publication, but have not been through the typesetting, pagination and proofreading processes, which may lead to differences between this version and the final one.

The final version of the manuscript will then appear in a regular issue of the journal.

E-publishing of this PDF file has been approved by the authors.

All legal disclaimers applicable to the journal apply to this production process as well.

Monaldi Arch Chest Dis 2024 [Online ahead of print]

To cite this Article:

Martins da Costa C, Amador AF, Pinto R, et al. **Same-day discharge after elective percutaneous closure of patent foramen ovale.** *Monaldi Arch Chest Dis* doi: 10.4081/monaldi.2024.2833

 ©The Author(s), 2024
Licensee [PAGEPress](#), Italy

Note: The publisher is not responsible for the content or functionality of any supporting information supplied by the authors. Any queries should be directed to the corresponding author for the article.

All claims expressed in this article are solely those of the authors and do not necessarily represent those of their affiliated organizations, or those of the publisher, the editors and the reviewers. Any product that may be evaluated in this article or claim that may be made by its manufacturer is not guaranteed or endorsed by the publisher.



Same-day discharge after elective percutaneous closure of patent foramen ovale

Catarina Martins da Costa,^{1,2} Ana Filipa Amador,^{1,2} Roberto Pinto,¹
Bruno Bragança,³ Inês Oliveira,³ João Carlos Silva,¹
Carla Sousa,¹ Rui André Rodrigues¹

¹Department of Cardiology, University Hospital Center of São João, Porto; ²Faculty of Medicine, University of Porto; ³Department of Cardiology, Tâmega and Sousa Hospital Center, Penafiel, Portugal

Correspondence: Catarina Costa, Department of Cardiology, University Hospital Center of São João, Alameda Prof. Hernâni Monteiro, 4200-319 Porto, Portugal.

Tel.: +351919266257

E-mail: catarinamarcosta@gmail.com

Contributions: all the authors made a substantial intellectual contribution, read and approved the final version of the manuscript and agreed to be accountable for all aspects of the work.

Conflict of interest: the authors declare that they have no competing interests, and all authors confirm accuracy.

Ethics approval and consent to participate: the study was performed according to the recommendations of Helsinki Declaration. Observational study is not mandatory to be proposed to the local ethical committee.

Patient consent for publication: not applicable.

Funding: none.

Availability of data and materials: raw data were generated at University Hospital Center of São João, Porto. Derived data supporting the findings of this study are available from the corresponding author on request. Data was collected anonymously.

Abstract

Percutaneous closure of the patent foramen ovale (PFO) is increasingly performed in specific patients with cryptogenic stroke or clinical evidence of a paradoxical embolism. This study was performed to determine the safety of same-day discharge (SDD) following such procedures.

This is a prospective, observational study of patients undergoing elective percutaneous PFO closure in a single tertiary center in Portugal between January 2020 and July 2023. Amplatzer™ devices (St. Jude Medical, St. Paul, MN, USA) and Nობblestich™ EL (HeartStitch, Inc., Fountain Valley, CA, USA) were used. After 6 months, the following events were looked at: post-procedural paroxysmal atrial fibrillation, stroke, unplanned cardiac re-hospitalization, urgent cardiac surgery, major vascular complications, pericardial effusions, device embolization, and death.

We studied 122 consecutive patients (52% female, 68; 48 ± 12 years old) who had elective percutaneous closure with success and no complications. Forty-nine (40%) had SDD. Amplatzer™ devices were used more frequently in the SDD group, while Nobblestich™ EL was more common in the overnight group. During the overnight group's follow-up period, there was one non-cardiovascular death; there were no further events.

SDD after elective percutaneous closure of PFO was shown to be a safe and successful patient management method, including Nobblestich™, which we describe for the first time. Our results prove the safety of this same-day discharge strategy. We hypothesize that in the near future, in selected cases, PFO closure might become an ambulatory procedure.

Key words: foramen ovale, percutaneous closure, hospital overnight, patient discharge.

Introduction

Patent foramen ovale (PFO) is a remnant of normal fetal anatomy that occurs in 25% of adults [1,2], and is infrequently an incidental finding with no clinical implications [3]. However, the existence of PFO has been linked to several clinical disorders, the most common of which are cryptogenic stroke and paradoxical embolism [4,5]. Current guidelines advise PFO closure in certain circumstances [6,7].

PFO closure is often performed percutaneously via a venous femoral approach, with a low rate of complications. Depending on the procedure, transoesophageal echocardiographic (TEE) guidance may be required. Overnight hospitalisation has been advised for monitoring potential peri-procedural complications.

As other elective catheterization laboratory procedures, PFO closure procedures could be performed as a same-day discharge (SDD) procedure [1]. So far, studies have shown no probable periprocedural problems appearing at 24-48 h that would otherwise warrant overnight hospitalisation, but there is a lack of data describing the safety and feasibility of SDD after percutaneous PFO closure [3,8,9].

As a result, we set out to assess the safety of SDD after PFO closure in a single tertiary cardiology department in Portugal.

Materials and Methods

Patients and clinical data

This prospective, observational study was conducted at Centro Hospitalar Universitário de São João, Porto, Portugal, between January 2020 and June 2023. Patients submitted to elective PFO closure with acute success and no complications during or immediately after the procedure were included consecutively. Clinical, socio-demographic, and procedural data were collected.

Procedure

All patients fasted from midnight and were admitted on the morning of the procedure. Irrespective of the device, all patients performed antibiotic prophylaxis with endovenous cefoxitin 2g before the procedure and 1g every 8h during 24h if no allergy history; in case of penicillin allergy with high risk of anaphylaxis clindamycin 900mg and gentamicin 5m/kg were used as a single dose. All PFOs were routinely closed under fluoroscopic guidance and, often, also with TOE guidance. The need for general anaesthesia versus standard intravenous sedation

was assessed at the time of diagnostic TOE. Femoral venous access was gained using a 7-14 French femoral sheath. Intra-venous heparin bolus was administered upon catheter passage into the left atrium. The femoral sheath was removed 4 hours after the procedure. Groin hemostasis was performed with manual and mechanical compression.

Concerning the devices used, Amplatzer™ devices (St. Jude Medical, St. Paul, MN, USA) including Amplatzer™ PFO Occluder, Amplatzer™ Septal Occluder and Amplatzer™ Cribiform Occluder, and Nobblestich™ EL device (HeartStitch, Inc., Fountain Valley, CA, USA) were used.

Regarding antithrombotic therapy, in general, in case of Amplatzer™ patients had to start (if naïve for antithrombotic therapy) double antiplatelet therapy for 1 month (mostly clopidogrel) and at least 6 months of mono antiplatelet (mostly aspirin); in case of indication for hypocoagulation (either direct oral anticoagulant (DOAC) or vitamin K antagonist (VKA), aspirin was added for 1 month. When Nobblestich™ EL was implanted, aspirin was added for one month if naïve for antithrombotic therapy; if already under antithrombotic therapy it was maintained.

The decision of SDD was operator based in case the patient fulfilled all safety criteria (Table 1). Before discharge patients had an electrocardiogram and echocardiogram performed. At discharge patients were advised to avoid intensive physical activity for 1 month; antibiotic prophylaxis during 6 months before dental procedures was recommended. All patients were followed at 6 months on the outpatient clinic and performed a transthoracic and transoesophageal echocardiogram with bubble test at this time.

Outcomes and clinical follow-up

Patients were followed during six months and the following complications were looked: post-procedural paroxysmal atrial fibrillation, stroke, unplanned cardiac re-hospitalisation, urgent cardiac surgery, major vascular complications, pericardial effusions, device embolization and death. Follow-up of all elective PFO closure patients was performed by reviewing the electronic medical records and at the 6-month appointment after procedure.

Statistical analysis

Categorical variables were summarized using frequencies and percentages, and the Fisher exact test was used to compare groups of patients. Continuous variables were

summarized using the mean and standard deviation, or the median and interquartile range (difference between the 75th and 25th percentiles) and compared using the unpaired t test or the Wilcoxon rank-sum test. A two-sided P value of 0.05 was considered statistically significant. At the time of the last follow-up, patients who did not experience the primary outcome were censored. SPSS 27 was used for statistical analysis (IBM, New York, EUA).

Results

Between January 2020 and July 2023, 122 patients had elective percutaneous PFO closure in our center; all procedures were successful, with no complications during or shortly after the treatment, and were all included. The mean age was 48 ± 12 years and 61 (52%) of patients were women. When comparing the overnight and SDD groups, the main cardiovascular risk factors were similar (Table 2). Most cases (115 patients, 95%) were conducted following a cryptogenic cerebrovascular, as shown in Table 2.

Overall, Amplatzer™ devices and Nობblestich™ EL were used in 62 (48%) and 68 (52%) of patients, respectively. In terms of discharge protocol, the SDD group had more Amplatzer™ devices implanted, while the overnight group had more Nობblestich™ EL implants (32 (65%) vs 51 (62%) patients; $p=0.02$). This difference was reflected in the overnight group's longer fluoroscopy time and use of higher femoral venous access sheaths diameters. The procedure features are summarised in Table 3.

Most patients (58, 89%) with Nობblestich™ EL procedure followed the described antithrombotic protocol; five patients performed a Amplatzer-like protocol (mono to double antiplatelet or added mono antiplatelet to DOAC for one month) and two patients changed from DOAC to antiplatelet therapy. Of the 52 patients (91%) treated with a Amplatzer device followed the described antithrombotic protocol; two patients who were previously on DOAC changed to DAPT (1 month of aspirin); and two patients treated with VKA changed to DAPT. Additional details may be found in Figure 1.

During a follow-up of 6-month, one patient died, four months after the procedure, due a non-cardiovascular cause (infection not related to the procedure). No other event was seen during this period. At the end of the follow up, cardiac imaging showed an overall success of 76% (63% on the overnight group and 95% on the same-day discharge group).

Discussion

This single-centre real-world study of patients presenting for elective percutaneous closure of PFO illustrates that the strategy of SDD is safe.

Our group matched those described in the literature. When compared to patients undergoing other percutaneous treatments, the younger age and lower frequency of conventional cardiovascular risk factors may help to explain the low occurrence of complications.

Only one patient out of a total of 122 demonstrated any of the predetermined outcomes, a non-cardiovascular mortality in the overnight group 4 months after the procedure. This reflects the safety of the procedure and follow-up, with no noticeable differences between the overnight and SDD groups. Despite this, the reported complication rate is as low as 1.4%, and the size of our cohort may be not large enough to report such infrequent adverse events difficulties.[3].

NobleStitch™ EL has been licenced in Europe for PFO closure and cardiovascular suturing since 2018. This unique technology arose as an alternative to nitinol double-disc occluders to minimise the risks associated with these devices, such as arrhythmias, thrombus development, embolization, and erosion. There is still little evidence detailing the efficacy and safety of the NobleStitch™ system; we report the safety of SDD for the first time by enrolling 17 patients in such conditions. Though this approach does not provide the same dramatic effect when embolization occurs but the need of larger venous access sheaths—with possible inherent access complications could be a concern. We did not observe in our cohort any difference in vascular complications in de SDD group.

After PFO closure, several complications may arise, and overnight hospitalisation has been the preferred way of management, primarily to watch for peri-procedural complications [3]. However, larger follow-up studies make no mention of complications occurring within 24 hours of the treatment [9,10]. This is, these trials reveal no significant potential periprocedural problems appearing at 24-48 h, which would ordinarily necessitate extensive observation and may warrant overnight hospitalisation.

Limitations

Because of the study methodology, sample size, and inherent selection bias, this single-centre prospective study has significant limitations and may be incapable of

detecting rare periprocedural complications. As this is a single-center study, generalisation of results may be hampered, and larger, multicentric studies are required to corroborate this evidence. Nonetheless, it mirrors real-world experience, which appears to be safe and with positive patient outcomes. Randomised controlled trials are required to evaluate safety and efficacy of day-case percutaneous PFO closure.

Conclusions

While guidelines are lacking recommendations on SDD, there is some evidence that PFO closure could become a day-case procedure. According to our findings, SDD is safe following percutaneous PFO closure. We hypothesize that in a near future, in selected cases, PFO closure might become an ambulatory procedure. Larger, randomized trials investigating the safety and efficacy of SDD following PFO closure is warranted.

References

1. Asbeutah AA, Junaid M, Hassan F, et al. Same day discharge after structural heart disease interventions in the era of the coronavirus-19 pandemic and beyond. *World J Cardiol* 2022;14:271-81.
2. Baumgartner H, De Backer J, Babu-Narayan SV, et al. 2020 ESC guidelines for the management of adult congenital heart disease. *Eur Heart J* 2021;42:563-645.
3. Prashar A, Shah S, Zhang R, et al. Safety and cost implications of same-day discharge following elective percutaneous closure of patent foramen ovale and atrial septal defects in Australia. *Hearts* 2021;2:543-50.
4. Paiva L, Dinis P, Providencia R, et al. Percutaneous patent foramen ovale closure: the Paradoxical cerebral embolism prevention registry. *Rev Port Cardiol* 2015;34:151-7.
5. Kent DM, Dahabreh IJ, Ruthazer R, et al. Device closure of patent foramen ovale after stroke: pooled analysis of completed randomized trials. *J Am Coll Cardiol* 2016;67:907-17.
6. Pristipino C, Sievert H, D'Ascenzo F, et al. European position paper on the management of patients with patent foramen ovale. General approach and left circulation thromboembolism. *Eur Heart J* 2019;40:3182-95.

7. Amin Z, Boudoulas K, Carroll J, et al. SCAI guidelines for the management of patent foramen ovale. 2022. Available from: <https://scai.org/publications/clinical-documents/scai-guidelines-management-patent-foramen-ovale>.
8. Nyboe C, Olsen MS, Nielsen-Kudsk JE, Hjortdal VE. Atrial fibrillation and stroke in adult patients with atrial septal defect and the long-term effect of closure. *Heart* 2015;101:706-11.
9. Amin Z, Hijazi ZM, Bass JL, et al. PFO closure complications from the AGA registry. *Catheter Cardiovasc Interv* 2008;72:74-9.
10. Mas JL, Derumeaux G, Guillon B, et al. Patent foramen ovale closure or anticoagulation vs. antiplatelets after stroke. *N Engl J Med* 2017;377:1011-21.

Table 1. Criteria for study inclusion (all required).

Criteria
Elective procedure
Any clinical staff acknowledges that the patients is not recommendable for SDD
Adequate family/third person support
Patient accepts to have SDD (shared decision)
Four-to-six-hour monitoring after procedure (before discharge)
No complication during or after procedure
No acute decompensation of previous condition (e.g. Heart failure; Hypertension; Asthma)
Same neurological status after procedure
Direct contact if any emergency is known by the patient and family
Patient understands medical therapy and clinical recommendations (including venous access)
Patient has antithrombotic therapy
Patient has a 6-month visit at the outpatient clinic

Table 2. Patients' baseline characteristics.

Variables – N (%)	Total 122 (100)	Overnight 73 (100)	SDD 49 (100)	P=
Female – N (%)	61 (52)	37 (51)	24 (49)	0.6
Age at repair, years - mean \pm SD	48 \pm 12	45 \pm 12	50 \pm 11	0.1
BMI, kg/m ² - median (IQR)	26 (5)	27 (6)	26 (3)	0.8
Smoking – N (%)	16 (13)	7 (9)	9 (18)	0.4
Diabetes Mellitus – N (%)	28 (22)	16 (21)	12 (24)	0.5
Dyslipidemia – N (%)	34 (28)	16 (22)	18 (37)	0.8
Hypertension – N (%)	30 (25)	18 (24)	12 (25)	0.5
Previous cryptogenic stroke	115 (95)	70 (86)	45 (91)	0.2
Previous paradoxical embolism	7 (5)	7 (9)	0 (0)	-

BMI, body mass index; SD, standard deviation; SDD, same-day discharge.

Table 3. Procedure details.

Variables – N (%)	Total 122 (100)	Overnight 73 (100)	SDD 49 (100)	P=
Amplatzer™ device – N (%)	57 (46)	25 (34)	32 (65)	0.03
Noblestich™ EL device – N (%)	65 (53)	48 (65)	17 (35)	0.03
Venous access size, Fr - median (IQR)	7 (7)	8 (7)	7 (1)	0.01
Fluroscopy time, min - median (IQR)	10 (11)	12 (11)	5 (9)	0.01

IQR, interquartile range; SDD, same-day discharge.

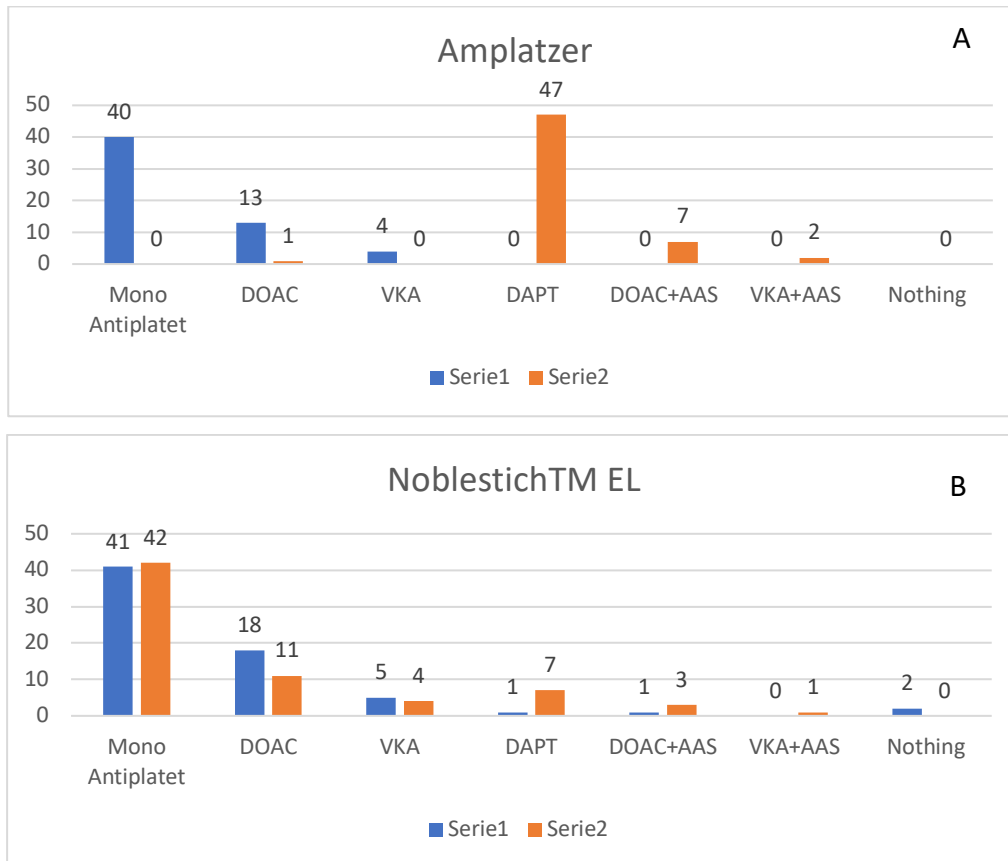

Figure 1. Antithrombotic management before and after Amplatzer (A) and Noblestich (B). Serie 1, before procedure; serie 2, after procedure; blue bar, before closure and orange bar after closure; AAS, aspirin; DAPT, double antiplatelet; DOAC, direct oral anticoagulant; VKA, vitamin K antagonist.