



Monaldi Archives for Chest Disease

elSSN 2532-5264

https://www.monaldi-archives.org/

**Publisher's Disclaimer**. E-publishing ahead of print is increasingly important for the rapid dissemination of science. The *Early Access* service lets users access peer-reviewed articles well before print / regular issue publication, significantly reducing the time it takes for critical findings to reach the research community.

These articles are searchable and citable by their DOI (Digital Object Identifier).

The **Monaldi Archives for Chest Disease** is, therefore, e-publishing PDF files of an early version of manuscripts that have undergone a regular peer review and have been accepted for publication, but have not been through the typesetting, pagination and proofreading processes, which may lead to differences between this version and the final one.

The final version of the manuscript will then appear in a regular issue of the journal.

E-publishing of this PDF file has been approved by the authors.

All legal disclaimers applicable to the journal apply to this production process as well.

Monaldi Arch Chest Dis 2023 [Online ahead of print]

To cite this Article:

Alonzo A, Di Fusco SA, Castello L, et al. **Tako-Tsubo syndrome in patients with COVID-19: a single centre retrospective case series**. *Monaldi Arch Chest Dis* doi: 10.4081/monaldi.2023.2675

©The Author(s), 2023 *Licensee* <u>PAGEPress</u>, Italy

Note: The publisher is not responsible for the content or functionality of any supporting information supplied by the authors. Any queries should be directed to the corresponding author for the article.

All claims expressed in this article are solely those of the authors and do not necessarily represent those of their affiliated organizations, or those of the publisher, the editors and the reviewers. Any product that may be evaluated in this article or claim that may be made by its manufacturer is not guaranteed or endorsed by the publisher.



# Tako-Tsubo syndrome in patients with COVID-19: a single centre retrospective case series

Alessandro Alonzo, <sup>1</sup>Stefania Angela Di Fusco,<sup>1</sup> Lorenzo Castello,<sup>1</sup> Andrea Matteucci,<sup>1</sup> Antonella Spinelli,<sup>1</sup> Gaetano Marino,<sup>1</sup> Stefano Aquilani,<sup>1</sup> Giuseppe Imperoli,<sup>2</sup> Furio Colivicchi<sup>1</sup>

<sup>1</sup>Clinical and Rehabilitation Cardiology Division; <sup>2</sup>Medicine Unit, Emergency Department, "San Filippo Neri" Hospital, ASL Roma 1, Rome, Italy

Corresponding author: Alessandro Alonzo, Clinical and Rehabilitation Cardiology Division, "San Filippo Neri" Hospital, ASL Roma 1, Via Giovanni Martinotti 20, 00135 Rome, Italy. E-mail: alessandro.alonzo@aslroma1.it

**Contributions:** all the authors made a substantive intellectual contribution, have read and approved the final version of the manuscript

**Ethics approval and consent to participate**: institutional review board approval was not required for this study as only de-identified compliant data were used in the analysis. The Data Protection Act and the Helsinki Declaration's principles were followed in the study.

**Availability of data and material**: All mentioned data in the paper are available in the medical records.

Conflict of interest: the authors declare that they have no competing interests.

No funding are provided for the study

#### Abstract

Growing evidence shows that COVID-19 is associated with an increase in Tako-Tsubo syndrome (TTS) incidence. We collected data from patients hospitalized in our multidisciplinary COVID-19 department who had a diagnosis of TTS during the second and third wave of the pandemic in Italy. We reported four cases of TTS associated with COVID-19. No patient had any classical trigger for TTS except for COVID-19. Mean age was 72 years (67-81) and all patients had a SARS-CoV-2-related interstitial pneumonia confirmed by computed tomography. Typical apical ballooning and transitory reduction in left ventricle (LV) systolic function with a complete recovery before discharge were observed in all patients. The mean LV ejection fraction (LVEF) at TTS onset was 42% (40-48%). ECG showed ST-segment elevation in two cases, while an evolution with negative T waves and QTc prolongation was observed in all patients. Three patients underwent coronary angiography. Two patients had Alzheimer's disease. The time interval from hospital admission to TTS onset was 4 (2-6) days, and the time interval from COVID-19 symptom onset to TTS diagnosis was 10 (8-12) days. COVID-19 may be a trigger for TTS, though TTS pathophysiology in COVID-19 patients remains unclear, likely due to its multifactorial nature.

Key words: Tako-Tsubo syndrome; COVID-19; myocardial injury.

#### Introduction

The coronavirus disease (COVID)-19 pandemic is still spreading worldwide. Since the first isolation of the novel coronavirus in Wuhan in December 2019, more than 631 million confirmed cases have been reported globally, causing approximately 6.5 million deaths [1]. Severe acute respiratory syndrome coronavirus 2 (SARS-CoV-2) infection is characterized by a wide range of symptoms, from mild flu-like symptoms to severe acute respiratory distress. In addition, a direct correlation between SARS-CoV-2 infection and an increased risk of developing cardiovascular (CV) complications, including acute cardiac injury, myocarditis, acute coronary syndrome

(ACS), arrhythmia, heart failure, and thromboembolic events, has emerged [2,3]. Among these complications, Tako-Tsubo syndrome (TTS) has also been reported [4,5]. TTS is a well-known stress-induced cardiomyopathy characterized by transient left ventricular (LV) dysfunction with temporary wall motion abnormalities (hypokinesia, akinesia, and/or dyskinesia), often involving the left ventricle apex and identified as apical ballooning. Clinical presentation may be indistinguishable from ACS, with angina and/or dyspnea, ECG abnormalities, including ST-segment elevation or depression, T wave inversion, and QTc prolongation, and elevated cardiac troponin serum levels [6,7]. Other clinical manifestations may be due to more severe LV dysfunction. These may include pulmonary oedema, cardiogenic shock, [8] and cardiac arrest [9]. Independent of clinical manifestations, TTS may be elicited by emotional or physical distress. The pathophysiology of TTS is unclear. Sympathetic nervous system activation with elevated catecholamine circulating levels plays a pivotal role in TTS development. However, several other mechanisms are also reported to contribute to its pathophysiology, such as inflammation, abnormal myocardial metabolism, microvascular dysfunction, and vasospasm [6]. Since 2003 when Abe et al. [10] reported the first criteria to recognize TTS, different diagnostic criteria have been proposed, though with a lack of worldwide consensus [11]. Currently, the most used criteria are those developed by the International Expert Consensus Document on TakoTsubo Syndrome, known as the InterTAK Diagnostic Criteria [7]. In the recent Fourth Universal Definition of Myocardial Infarction, TTS is classified as a myocardial injury [12]. Growing evidence suggests that COVID-19 is related to an increase in TTS incidence, possibly due to psychological, social, and economic stress. In this context, a recent retrospective analysis conducted in the Veneto region of Italy showed a significant increase in the number of TTS cases during the first and second wave of the COVID-19 pandemic (+15.6%, p=0.03 and +12.5%, p=0.04 compared to 2018 and 2019, respectively) [13]. In addition, Jabri et al. reported a 7.8% incidence of stress-induced cardiomyopathy among patients presenting with ACS, which was significantly higher than that reported prior to the pandemic [14]. In the same period, another multicenter Italian study found a high TTS incidence rate of 9.8% in COVID-19 patients presenting with ACS (3 of 31 patients) [15]. Moreover, during the first wave of the pandemic, a global survey including more than 1216 patients evaluated the echocardiography features of hospitalized patients with confirmed or likely COVID-19 and reported that approximately 2% of these patients had concomitant stress-induced cardiomyopathy, a rate significantly higher than that reported in the general population [16]. Finally, another study performed in 2020 at Mount Sinai Hospital demonstrated that 4.2% of 118 COVID-19 hospitalized patients had echocardiographic findings compatible with TTS [17]. In this article, we report a case series of patients hospitalized for COVID-19 who were diagnosed with TTS during the hospitalization.

#### Materials and Methods

We retrospectively studied all adult patients (>18 years) hospitalized in our multidisciplinary COVID-19 department who had a diagnosis of TTS. A confirmed case of COVID-19 was defined as the concomitant presence of a positive naso-pharyngeal swab for SARS-CoV-2 analyzed by reverse transcriptase polymerase chain reaction (PCR) assay and SARS-CoV-2-related interstitial pneumonia. Lung involvement was assessed by computed tomography (CT) imaging. The criteria to hospitalize patients were: 1) the presence of symptoms and signs of mild-moderate COVID-19 pulmonary involvement, and 2) paO2/FIO2 ratio > 200. It is important to remark that on this basis all patients hospitalized in our COVID-19 department had a concomitant, albeit clinically mild, SARS-CoV-2 related pneumonia. TTS was diagnosed according to the InterTAK diagnostic criteria (Table 1) [7]. The study comprised the second and third wave of the pandemic in Italy, more precisely from 1<sup>st</sup> November 2020 to 31<sup>st</sup> May 2021.

#### Results

Over the study period, 635 patients were admitted to our COVID-19 department. Among these, we report four cases, two males and two females, with TTS associated with COVID-19. Mean age was 72 years (67-81). One patient was a current smoker (25%), two patients (50%) had arterial hypertension, and among these one also had a previous diagnosis of diabetes mellitus type 2 and dyslipidaemia (25%). One patient had permanent atrial fibrillation (25%). For three patients (75%), the clinical presentation upon hospital admission was fever and dyspnea and for one, fatigue and mental confusion. Two patients (50%) had Alzheimer's disease. The exact duration of the disease was unknown, though patient 1 had an early-onset form. No patient had any established trigger for TTS except for COVID-19. Three patients were admitted to our department from the emergency room of our hospital and one patient was transferred from an intensive care unit of another centre after the stabilization of a critical respiratory distress syndrome that required oro-tracheal intubation. Three patients (75%) had bilateral interstitial pneumonia documented on CT scan and one had monolateral involvement of the lung parenchyma. ECG findings in the acute phase were characterized in two cases by anterior ST-segment elevation and in the other two cases by T wave inversion. All patients showed QTc prolongation on ECG in the sub-acute phase and at discharge (Figure 1). Moreover, the typical apical ballooning/akinesia and a transient reduction in left ventricle (LV) systolic function were present in all four patients. The mean LV ejection fraction (LVEF) at TTS onset was 42% (40-48%) with a complete recovery before discharge. In the acute phase, all patients were transferred to the ICU, which was part of our department, with a median stay of 9 days. The long ICU stay duration was due primarily to intercurrent superinfections. The mean value of high-sensitivity cardiac troponin T (hs-cTnT) peak was 748 ng/L. All patients had the typical mild increase in TnT(hs) levels in the acute phase of TTS, with a subsequent progressive reduction (TnT peak is reported in Table 2). During the hospital stay, no significant changes were found for D-dimer, while CRP levels initially increased to progressively decrease before discharge. The mean value

of C-reactive protein (CRP) was 5.3 mg/dl at admission and <0.6 mg/dl at discharge. No significant changes were observed for haemoglobin (Hb), white blood cell (WBC) count, platelets (PLTs), creatinine, or D-dimer values between admission and discharge. Cathecolamine levels were not checked. At TTS onset, all patients were in a COVID-19 status requiring oxygen but always with a P/F ratio >200. None needed mechanical ventilation. Three patients underwent coronary angiography, with no evidence of significant abnormalities of epicardial coronary arteries in two cases. One patient had an intramyocardial bridge and a subcritical lesion (40%) on the left anterior descending (LAD) artery and a left coronary fistula to the pulmonary artery. None of the patients who underwent coronary angiography perfomed left ventriculography. One patient did not undergo coronary angiography because of an intercurrent episode of haemorragic shock due to a spontaneous psoas muscle haematoma. We based our diagnosis on clinical presentation, ECG abnormalities, hs-TnT serum levels, and echocardiographic findings. In the acute phase, one patient needed vasopressors and another experienced an episode of atrial fibrillation. In one patient, a differential diagnosis between TTS and MINOCA (myocardial infarction with non-obstructive coronary artery) was discussed, but we leaned towards TTS mostly due to the echocardiographic features. Apical ballooning and its restoration was decisive for our conclusion. One patient had a dubious echocardiographic image of apical thrombosis in the acute phase, a very rare complication of TTS. However, it was no longer visible in subsequent exams and it did not influence the following therapeutic strategy. In our case series, no fatal events were observed during hospitalization. The time interval from hospital admission to TTS onset was 4 (2-6) days, while the time interval from COVID-19 symptom presentation to TTS diagnosis was 10 (8-12) days. Mean hospital stay was 32 days (26-37). The clinical features of our patients are presented in Table 3.

#### Discussion

In our case series, we retrospectively evaluated data from four patients primarily hospitalized for COVID-19 who developed TTS during the hospital stay. To our

knowledge, this case series is one of the largest reported by a single centre [18]. All TTS diagnoses were based on clinical presentation, ECG abnormalities, hs-TnT serum levels, and echocardiographic findings. Coronary angiography was performed in three patients (one urgently and two deferred). Conversely, the fourth patient did not perform cardiac catheterization due to an intercurrent haemorrhagic complication. Consistent with other literature data [19], all patients in our population developed the typical apical ballooning and akinesia with a subsequent transient reduction of LVEF and all patients recovered systolic function without sequelae. Although literature data report a greater TTS prevalence in females, in our small case series collected during the pandemic males comprised half of the cases. Another interesting finding in our study was the prevalence (50%) of cognitive impairment. However, the association between TTS and dementia was previously reported in scientific literature, albeit rarely, and dementia can contribute to TTS development [20-21]. Our percentage may be vitiated by the multidisciplinary nature of our COVID-19 department, in which we admitted patients with multiple comorbidities. Another interesting finding of our case series was the time interval between COVID-19 symptom onset and TTS development, which was approximately 10 days, an interval consistent with what was observed in a systematic review of published cases [4]. This time interval seems to coincide with the peak of the phenomenon known as "cytokine storm" [22], suggesting a possible pathophysiological role of cytokine release in triggering a catecholaminergic surge [23] and the subsequent myocardial stunning typical of TTS [6]. However, TTS pathophysiology in COVID-19 patients remains unclear, likely due to its multifactorial nature. Overall, the main potential mechanisms underlying TTS in patients with COVID-19 include: 1) the direct action of SARS-CoV-2, which is able to produce myocardial injury with different mechanisms, such as direct cardiomyocyte damage, or by inducing myocardial interstitial fibrosis, hypoxia, coronary plaque destabilization, and dysregulation of immune response [24]; 2) the psychological distress of being in a pandemic state. In this context, literature shows that TTS incidence increases in the days immediately following disasters [25], such as after the

earthquake recorded in Niigata Prefecture in Japan in 2004 [26]; 3) the emotional stress associated with COVID-19 diagnosis, the physical stress of the infection itself, and respiratory conditions, such as hypoxia and oro-tracheal intubation [27]. Furthermore, quarantine and self-isolation can also trigger TTS due to the depression, stress, insomnia, anxiety, and frustration experienced by isolated patients [28,29]; 4) the direct effect of the "cytokine storm", which determines the intense release of proinflammatory cytokines and chemokines (e.g. Tumor Necrosis Factor alpha, Interleukin-6, and Interleukin-1 beta) that can lead to organ damage [30] and catecholaminergic surge [31]; and 5) microvascular dysfunction, which may also represent a common pathophysiologic mechanism of COVID-19 [32,33] and TTS [6] (Figure 2). The major limitations of our study are the small number of cases and the retrospective data collection. Other important limitations are the lack of magnetic resonance imaging (MRI) data, the lack of a clear definition of the coronary tree in one patient due to a haemorrhagic complication and the missed dosage of the available circulating factors which could help us to better understand the pathophysiological mechanism of the development of TTS in COVID-19 patients (e.g., cathecolamines or IL-1 and IL-6 levels). However, these limitations should be interpreted in light of the pandemic context in which all diagnostic processes and hospital pathways were reorganized and most resources were directed to cope with the acute and critical phase.

#### Conclusions

Despite efforts to investigate a possible relationship between COVID-19 and TTS, the real incidence of TTS and its pathophysiology remain unknown, though our observations may add useful information to understand the role of COVID-19 in the pathogenesis of TTS. More data and larger, prospective, and multicentric studies are required to clarify the exact mechanism through which SARS-CoV-2 may lead to TTS.

### References

- World Health Organization. Coronavirus 2019 (COVID 19) situation report. 219. Available from: https://www.who.int/emergencies/diseases/novel-coronavirus-2019/situation-reports
- 2. Kwenandar F, Japar KV, Damay V et al. Coronavirus disease 2019 and cardiovascular system: A narrative review. Int J Cardiol Heart Vasc 2020;29:100557.
- 3. Nishiga M, Wang DW, Han Y et al. COVID-19 and cardiovascular disease: from basic mechanisms to clinical perspectives. Nat Rev Cardiol 2020;17:543-58.
- Singh S, Desai R, Gandhi Z, et al. Takotsubo syndrome in patients with COVID-19: a systematic review of published cases. SN Compr Clin Med 2020;2:2102-8.
- 5. Finsterer J, Stöllberger C. SARS-CoV-2 triggered Takotsubo in 38 patients. J Med Virol 2021;93:1236-8.
- 6. Lyon AR, Citro R, Schneider B et al. Pathophysiology of Takotsubo syndrome: JACC state-of-the-art review. J Am Coll Cardiol 2021;77:902-21.
- 7. Ghadri JR, Wittstein IS, Prasad A, et al. International Expert Consensus Document on Takotsubo Syndrome (Part I): clinical characteristics, diagnostic criteria, and pathophysiology. Eur Heart J 2018;39:2032-46.
- 8. Di Vece D, Citro R, Cammann VL, et al. Outcomes associated with cardiogenic shock in Takotsubo syndrome. Circulation 2019;139:413-5.
- 9. Gili S, Cammann VL, Schlossbauer SA, et al. Cardiac arrest in takotsubo syndrome: results from the InterTAK Registry. Eur Heart J 2019;40:2142-51.
- 10. Abe Y, Kondo M, Matsuoka R, et al. Assessment of clinical features in transient left ventricular apical ballooning. J Am Coll Cardiol 2003;41:737-742.
- 11. Scantlebury DC, Prasad A. Diagnosis of takotsubo cardiomyopathy. Circ J 2014;78:2129-39.
- 12. Thygesen K, Alpert JS, Jaffe AS, et al. Fourth universal definition of myocardial infarction (2018). ESC Scientific Document Group. Eur Heart J 2019;40:237-69.
- 13. Zuin M, Mugnai G, Anselmi M, et al. Takotsubo syndrome during COVID-19 pandemic in the Veneto Region, Italy. Viruses 2022;14:1971.
- 14. Jabri A, Kalra A, Kumar ,A et al. Incidence of stress cardiomyopathy during the coronavirus disease 2019 pandemic. JAMA Netw Open 2020; 3:e2014780.
- 15. Secco GG, Tarantini G, Mazzarotto P, et al. Invasive strategy for COVID patients presenting with acute coronary syndrome: The first multicenter Italian experience. Catheter Cardiovasc Interv 2021;97:195-8.
- 16. Dweck MR, Bularga A, Hahn RT, et al. Global evaluation of echocardiography in patients with COVID-19 . Eur Heart J Cardiovasc Imaging 2020;21:949-58.

- 17. Giustino G, Croft LB, Oates CP, et al. Takotsubo cardiomyopathy in COVID-19. J Am Coll Cardiol 2020;76:62829.
- 18. Arroyo-Rodríguez C, Victoria-Nandayapa JR, López-Aceves M, et al. Takotsubo syndrome in COVID-19: a case series study. Echocardiography 2022;39:920-34.
- 19. Techasatian W, Nishimura Y, Nagamine et al. Characteristics of Takotsubo cardiomyopathy in patients with COVID-19: systematic scoping review. Am Heart J Plus 2022;13:100092.
- 20. Zuin M, Dal Santo P, Picariello C, et al. Takotsubo cardiomyopathy in an elderly woman with Alzheimer's disease: a rare association. Case Report and mini-review of the literature. J Am Geriatr Soc 2016;64:916-7.
- 21. Ito M, Fukui K, Miyamoto N, et al. Takotsubo cardiomyopathy in a bedridden patient with dementia and communication difficulties due to Alzheimer's disease. J Rural Med 2022;17:89-93.
- 22. Fajgenbaum DC, June CH. Cytokine storm. N Engl J Med 2020;383:2255-73.
- 23. Staedtke V Papadopoulos N, Kinzler KW, et al. Disruption of a self-amplifying catecholamine loop reduces cytokine release syndrome. Nature 2018;564:273-7.
- 24. Babapoor-Farrokhran S, Gill D, Walker J, et al. Myocardial injury and COVID-19: Possible mechanisms. Life Sci 2020;253:117723.
- 25. Dai K, Shiode N, Nakano Y. Disaster-related Takotsubo syndrome A lesson from the great East Japan earthquake and tsunami on March 11, 2011. Circ J 2021;85:1840-1.
- 26. Sato M, Fujita S, Saito A, et al. Increased incidence of transient left ventricular apical ballooning (so-called 'Takotsubo' cardiomyopathy) after the mid-Niigata Prefecture earthquake. Circ J 2006;70:947-53.
- 27. Meyer P, Degrauwe S, Van Delden C, et al. Typical takotsubo syndrome triggered by SARS-CoV-2 infection. Eur Heart J 2020;41:1860.
- 28. Brooks SK, Webster RK, Smith LE, et al. The psychological impact of quarantine and how to reduce it: rapid review of the evidence. Lancet 2020;395:912-920.
- 29. Salari N, Hosseinian-Far A, Jalali R, et al. Prevalence of stress, anxiety, depression among the general population during the COVID-19 pandemic: a systematic review and meta-analysis. Global Health 2020;16:57.
- 30. Nishiga M, Wang DW, Han Y, et al. COVID-19 and cardiovascular disease: from basic mechanisms to clinical perspectives. Nat Rev Cardiol 202017: 543-58.
- 31. Okura H. Update of takotsubo syndrome in the era of COVID-19. J Cardiol 2021;77:361-9.
- 32. Yin J, Wang S, Liu Y, et al. Coronary microvascular dysfunction pathophysiology in COVID-19. Microcirculation 2021;28:e12718.

33. Cenko E, Badimon L, Bugiardini R, et al. Cardiovascular disease and COVID-19: a consensus paper from the ESC Working Group on Coronary Pathophysiology & Microcirculation, ESC Working Group on Thrombosis and the Association for Acute CardioVascular Care (ACVC), in collaboration with the European Heart Rhythm Association (EHRA). Cardiovasc Res 2021;117:2705-29. **Table 1.** InterTAK diagnostic criteria [7].

## International Tako-tsubo diagnostic criteria

 Patients show transient left ventricular dysfunction (hypokinesia, akinesia, or dyskinesia) presenting as apical ballooning or midventricular, basal, or focal wall motion abnormalities. Right ventricular involvement can be present.
 Besides these regional wall motion patterns, kinetic abnormalities may transition from one region to another.

2. An emotional and/or physical trigger can precede the Tako-tsubo syndrome event, but this is not obligatory.

3. Neurologic events (e.g., subarachnoid haemorrhage, stroke/transient ischaemic attack, or seizures) as well as pheochromocytoma may serve as triggers for Tako-tsubo syndrome.

4. New ECG abnormalities are present (ST-segment elevation, ST-segment

depression, T-wave inversion, and QTc prolongation); however, rare cases exist without any ECG changes.

5. Levels of cardiac biomarkers (troponin and creatine kinase) are moderately elevated in most cases; significant elevation of brain natriuretic peptide is common.

6. Significant coronary artery disease is not a contradiction in Tako-tsubo syndrome.

7. Patients have no evidence of infectious myocarditis.

8. Postmenopausal women are predominantly affected.

**Table 2.** Laboratory findings.

	Haemoglobin		WBC		PLTs		Creatinine		hs-CRP			D-Dimer		Peak hs-cTnT	
	(g/dl)		(x10³/uL)		(x10³/uL)		(mg/dl)		(mg/dl)			(ug/ml)		(ng/L)	
	Admission	Discharge	Admission	Discharge	Admission	Discharge	Admission	Discharge	Admission	Peak	Discharge	Admission	Discharge		
Patient 1	15.3	13.9	6800	16830	271	387	1.06	0.92	4.18	5.92	<0.6	0.95	0.45	1277	
Patient 2	12.8	11.3	7590	6890	287	290	1.01	0.75	4.23	7.43	<0.6	1.78	1.66	1076	
Patient 3	11.9	9.1	4270	2590	161	201	1.03	0.83	1.48	14.86	<0.6	0.27	0.39	429	
Patient 4	11	11.7	6480	8330	300	302	1.17	1.28	11.31	30.78	<0.6	0.71	0.48	212	

Haemoglobin (Hb), White Blood Cells (WBC), Platelets (PLTs), high sensitivity C Reactive Protein (hsCRP), high sensitivity-cardiac Troponin T (hs-cTnT)

Patient	Age	Sex	CVD risk	Past	Presenting	Chest	ECG	ECG findings	Cardiac	Coronary	Complications	Time from
	(years)		factors	medical	symptoms	imaging	findings	at discharge	imaging	angiography		COVID 19
				history			at TTS					to TTS
							onset					diagnosis
n.1	69	М	None	Alzheimer ′s disease	Fever, fatigue, dyspnea	Bilateral interstitial pneumonia	ST-segment elevation in V3-V6	Negative T waves with Qtc prolongation	Apical akinesia with LVEF 40%	Non-significant lesions	None	16
n.2	81	F	Arterial hypertension	Permanent atrial fibrillation Alzheimer 's disease	Fatigue Mental confusion	Bilateral parenchymal consolidations , ground glass and crazy paving areas	ST-segment elevation in V2-V3	Negative T waves with Qtc prolongation	Apical akinesia with LVEF 42% and dubious image of apical thrombosis	Not performed	Haemorragic shock due to spontaneous psoas muscle haematoma	10
n.3	67	F	Arterial hypertension Diabetes mellitus Dyslipidaemia	Colon cancer surgically treated	Fever Dyspnea	Monolateral ground glass areas	Negative T waves and repolarizatio n phase alterations	Negative T waves with Qtc prolongation	Apical akinesia with LVEF 48%	Tortuosity Non-significant lesions	None	9
n.4	72	М	Smoking history	None	Fever Dyspnea	Bilateral interstitial pneumonia	Negative T waves from V1-V6, infero- lateral diphasic T waves and QTc prolongatio n	Negative T waves with Qtc prolongation	Apical ballooning with LVEF 40%	Intramyocardial bridge and subcritical lesion (40%) on LAD artery Left coronary fistula to the pulmonary artery	Atrial fibrillation Critical respiratory distress syndrome requiring intubation	9

Table 3. Patient demographic and clinical characteristics, ECG and imaging findings, and clinical course.

Cardiovascular disease (CVD), Left Ventricle Ejection fraction (LVEF), Tako-Tsubo syndrome (TTS), left anterior descending (LAD), COrona Virus Disease (COVID)-19.

## Figure 1. ECG showing diffuse negative T waves with QTc prolongation (549 msec).

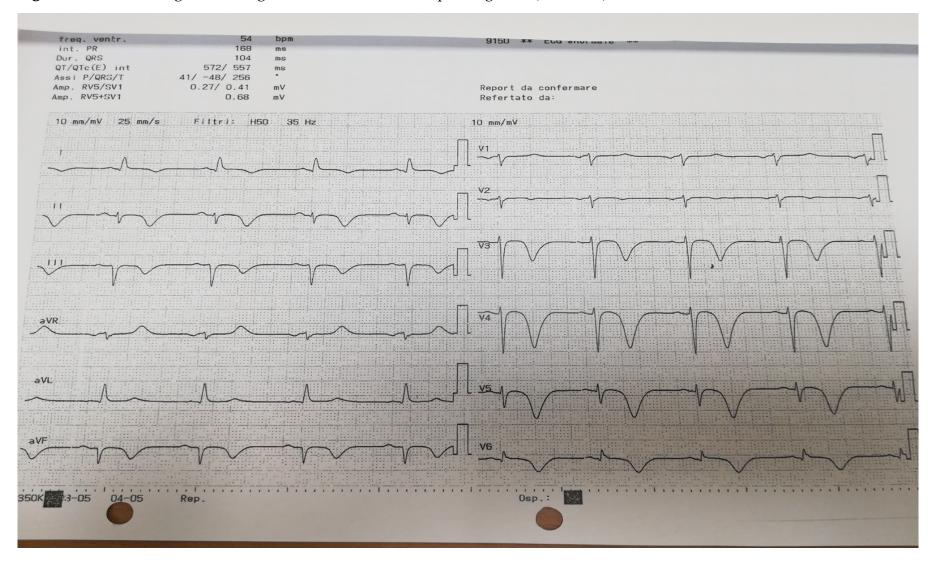

Figure 2. Multifactorial potential pathophysiologic mechanisms triggering TTS in COVID-19 patients.

