



Monaldi Archives for Chest Disease

elSSN 2532-5264

https://www.monaldi-archives.org/

Publisher's Disclaimer. E-publishing ahead of print is increasingly important for the rapid dissemination of science. The *Early Access* service lets users access peer-reviewed articles well before print / regular issue publication, significantly reducing the time it takes for critical findings to reach the research community.

These articles are searchable and citable by their DOI (Digital Object Identifier).

The **Monaldi Archives for Chest Disease** is, therefore, e-publishing PDF files of an early version of manuscripts that have undergone a regular peer review and have been accepted for publication, but have not been through the typesetting, pagination and proofreading processes, which may lead to differences between this version and the final one.

The final version of the manuscript will then appear in a regular issue of the journal.

E-publishing of this PDF file has been approved by the authors.

All legal disclaimers applicable to the journal apply to this production process as well.

Monaldi Arch Chest Dis 2023 [Online ahead of print]

To cite this Article:

Bota E-C, Koumoundourou D, Ravazoula P, et al. A comprehensive analysis of GATA3 expression in carcinomas of various origins with emphasis on lung carcinomas. *Monaldi Arch Chest Dis* doi: 10.4081/monaldi.2023.2641

© CThe Author(s), 2023 Licensee PAGEPress, Italy

Note: The publisher is not responsible for the content or functionality of any supporting information supplied by the authors. Any queries should be directed to the corresponding author for the article.

All claims expressed in this article are solely those of the authors and do not necessarily represent those of their affiliated organizations, or those of the publisher, the editors and the reviewers. Any product that may be evaluated in this article or claim that may be made by its manufacturer is not guaranteed or endorsed by the publisher.



A comprehensive analysis of GATA3 expression in carcinomas of various origins with emphasis on lung carcinomas

Eirini-Chrisovalanto Bota,¹ Dimitra Koumoundourou,¹ Panagiota Ravazoula,¹ Vasiliki Zolota,^{1,2} Charalambia Psachoulia,¹ Maria Kardari,¹ Theodoros Karampitsakos,³ Argyrios Tzouvelekis,³ Vasiliki Tzelepi,^{1,2} Fotios Sampsonas³

¹Department of Pathology and Cytopathology, University Hospital of Patras ²Department of Pathology, University of Patras ³Department of Respiratory Medicine, University of Patras, Greece

Corresponding Author: Fotios Sampsonas, Department of Respiratory Medicine, University of Patras, 26504 Patras, Greece. Tel/fax: +30.2610999500. E-mail: fsampsonas@upatras.gr

Acknowledgments: The authors would like to thank Maria Roumelioti, Department of Pathology and Cytology, University Hospital of Patras, for her help with immunohistochemical staining of the slides.

Funding: None

Contribution: All the authors have read and approved the final version of the manuscript and agreed to be accountable for all aspects of the work.

Conflict of interest: The authors declare no conflict of interest.

Availability of the data and materials: The datasets used and/or analyzed during the current study are available from the corresponding author on reasonable request.

Ethics approval and consent to participate: The study protocol was approved by the University Hospital of Patras Committee for Research, Morality and Ethics (#246/14.05.2021).

Patient consent for publication: Not applicable **Informed consent:** The manuscript does not contain any individual personal data in any form.

Availability of data and materials: All data underlying the findings are fully available.

Abstract

GATA3 is a transcription factor involved in the embryogenesis of multiple human tissues and organs and in maintaining cell differentiation and tissue homeostasis in the adult organism. GATA3 is also involved in carcinogenesis and is regarded as a sensitive marker for urothelial and breast carcinomas, albeit expression in carcinomas of non-breast/urothelial origin has been frequently reported. In this study, we sought to examine the extent and intensity of GATA3 expression in various carcinomas, mainly lung, urothelial, and breast and various other primary sites. Patients with breast carcinoma (n=40), carcinoma of the urinary bladder/renal pelvis (n=40), lung carcinoma (n=110) and various other origins (n=45) were included in the study. One hundred and sixty-five patients had a primary tumour diagnosis, and 70 cases had a metastatic tumour diagnosis. Our results showed that GATA3 expression was significantly more common in carcinomas of the breast, urinary bladder and renal pelvis compared to all other origins. All primary and 93% of metastatic urinary bladder carcinomas and 94% of the primary and 80% of metastatic breast carcinomas expressed GATA3. Expression was lower in non-urothelial histology of urinary primaries and in triple-negative breast carcinomas (TNBC). Focal staining, mostly faint, was seen in 5.6% of the primary lung adenocarcinomas and 35% of the primary lung squamous cell carcinomas. More extensive and intense staining was seen in 3.7% of the primary lung adenocarcinomas and 12% of the primary lung squamous cell carcinomas. Expression, mostly focal was also seen in 30% of the metastatic lung carcinomas. Finally, high expression was seen in 12.5% of the other tumours (one metastatic pancreatic carcinoma, one metastatic salivary gland adenocarcinoma NOS, one metastatic squamous cell carcinoma of the skin, one primary uterine cervix serous carcinoma, and one squamous cell carcinoma of the head and neck) and focal expression was present in another 22% of them. No ideal cut-off for positivity for GATA3 staining could be identified, as increasing the cut-off in either the extent or the intensity of staining increased specificity but decreased sensitivity. In conclusion, our study shows that although GATA3 staining is very helpful in everyday practice in determining breast/urothelial origin of carcinomas there are two caveats in its use: the first is that nonclassical histologies of urothelial carcinomas and TNBC may be negative for the marker and secondly carcinomas of various origins may show (although rarely) intense positivity.

Key words: GATA3; urothelial carcinoma; breast carcinoma; lung carcinoma; sensitivity; specificity.

Introduction

GATA3 belongs to the GATA family of transcription factors named after the DNA sequence (A/T)GATA(A/G) that is recognized by all members of the family [1]. A pioneer activity has been reported for the GATA family of transcription factors, meaning that they can bind heterochromatic areas in the DNA and enhance the recruitment of additional transcription factors thus opening the chromatin to an euchromatin state [2,3]. GATA3 is involved in the embryogenesis of multiple human tissues and organs [1,4] and especially in the development of T-cells in the thymus [1,4], in trophoblastic differentiation [1], haematopoiesis [5], mammary gland morphogenesis and luminal cell differentiation [6,7] and kidney and urogenital duct development [8,9]. Deletion/mutations of the *GATA3* gene have been associated with hypoparathyroidism, sensorineural deafness and renal anomaly (HDR) syndrome, an autosomal dominant genetic disease also known as Barakat syndrome (OMIM#146255) [10]. A role for the GATA family of proteins in the maintenance of cell differentiation and tissue homeostasis in the adult organism [7,11,12] has also been proposed. In particular, GATA3 has been shown to be involved in various processes, including luminal cell differentiation [6], sympathetic neuron survival [13] and haematopoietic stem cells self-renewal [14].

GATA3 is also involved in carcinogenesis. GATA3 mutations have been observed in breast carcinomas [15] and a tumour suppressor role has been attributed to GATA3 in breast [16,17] and urothelial carcinomas [18,19]. The exact role of GATA3 in tumorigenesis may be site-dependent as a tumour-promoting role has been described in other tumours [20,21] GATA 3 has also been implicated in therapy resistance [22].

Pathologists across the world have been using GATA3 to support a urothelial or breast origin of carcinomas, based on studies that have identified immunohistochemical expression of GATA3 as a sensitive marker for urothelial [23] and breast [24,25] carcinomas. A positive prognostic role has also been attributed to GATA3 expression in breast carcinomas [26]. The last years an increasing number of studies have reported GATA3 expression in carcinomas of various other origins. Expression in carcinomas of non-breast/urothelial origin is usually focal and/or faint, thus, utility of GATA3 in the clinical setting remains high. However, the extent and intensity of GATA3 expression in carcinomas of non-urothelial/breast origin and the cutoff value associated with better sensitivity and specificity in identifying a breast and urothelial origin has not been studied in detail before.

In this study, we sought to examine the extent and intensity of GATA3 expression in carcinomas of the lung, urothelial, breast and various other primary sites in an effort to better describe the

level of GATA3 expression across various tumours and define the cut-off value associated with higher sensitivity and specificity in identifying the primary site of the tumour. The objective of the study was to investigate the accuracy of GATA3 as a marker of breast and urothelial origin and highlight potential pitfalls in its use as a diagnostic marker.

Materials and Methods

Patients

The electronic database of the Department of Pathology of the University Hospital of Patras was searched for histopathological cases in which a GATA3 immunohistochemistry was performed as part of the diagnostic workup of the tumour in the years 2017-2020. Slides were retrieved from the archives of the Department of Pathology and reviewed by three pathologists (E-CM, PR and VT). The electronic files of the patients were reviewed (by FS) to determine the primary site of the tumour. In total, 138 cases were retrieved. In addition, 97 cases with a primary lung carcinoma diagnosis, for which adequate material for immunohistochemical studies was available, were retrieved from the electronic files of the Department of Pathology from the years 2017-2020 and subjected to immunohistochemical staining with the same GATA3 antibody. The study has been approved by the University Hospital of Patras Committee for Research, Morality and Ethics (#246/14.05.2021).

In total 235 cases were included in the study: 165 patients had a primary tumour diagnosis and 70 cases had a metastatic tumour diagnosis. As expected, more samples from primary carcinomas, compared to metastatic carcinomas, were retrieved, as primary carcinomas are more commonly operated on and biopsied and material from primary tumours is usually more abundant for further studies. The mean age of the patients was 64 years old (standard deviation-SD: 12) for the primary cases and 66 years old (SD: 11) for the metastatic cases. Eighty-nine cases were surgical excision specimens, 60 were surgical biopsies, 49 were endoscopic biopsies, 36 were fine needle aspirations/biopsies, and one was a bone marrow biopsy. The primary site and histologic type of the tumours are shown in Supplementary Table 1.

Methods

Immunohistochemistry was performed as previously described [27]. Briefly, 4 µm tissue sections were incubated with EDTA pH9 at 600W in a microwave for 20 min. Then primary GATA 3 (1:100, Cell Marque, clone) antibody was added. Envision (Dako, Carpentaria, CA,

USA) was used as the detection system. Sections were counterstained with Harris' acidified haematoxylin.

Immunohistochemical evaluation

All slides were reviewed by two experienced pathologists (PR and VT) and one junior pathologist (E-CM). All reviewers were blinded to the primary site and histologic-type diagnosis of the tumour. Only nuclear staining was evaluated as GATA3 is a transcription factor and only nuclear expression is considered specific for diagnostic purposes. A weak cytoplasmic staining was seen in some cases but was considered as non-specific and was not scored. The percentage of cells showing positive nuclear expression (1%, 5%, 10% and then in increments of 10 up to 100%) and the intensity of staining (1+, 2+ and 3+) were assessed. The percentage of staining was divided into negative, 1:1-30%, 2:40-70% and 3:>70%. The intensity of staining was multiplied by the level of staining to obtain a combined score (scale 0-9). Both the % of staining (labelled as extent) and the combined score were used for further analysis. In addition, for comparisons between the expression of GATA3, ER and PR, the level of staining was multiplied by the intensity of staining for a total combined score of 0-300.

Statistical analysis

Patient characteristics and biomarker expression data were summarized with descriptive statistics (mean, median and standard deviation-SD) and contingency tables. The chi-square test was used to compare the expression of GATA3 among the different histologic types and primary sited. Pearson's correlation was used to compare the relationship between the GATA3 and ER/PR. All reported p-values are two-sided at a significance level of 0.05. Analyses were performed using SPSS (SPSS Inc. Released 2009. PASW Statistics for Windows, Version 18.0. Chicago: SPSS Inc)

Results

GATA3 expression was seen in 121 cases (51.5%) whereas 114 cases (48.5%) were negative. Faint to moderate staining was seen in adjacent lymphocytes, which served as a positive control in the negative cases. Among the positive cases, the extent of staining was 1 (1-30%) in 39 cases, 2 (40-70%) in 18 cases and 3 (>70%) in 64 cases and intensity was 1+ in 37 cases, 2+ in 42 cases and 3+ in 42 cases. GATA3 expression was significantly more common in carcinomas of the breast, urinary bladder and renal pelvis compared to all other origins, both in the primary (p<0.001) and the metastatic (p<0.001) setting (Table 1). Mean and standard deviation of expression levels in carcinomas of the breast, urinary bladder, renal pelvis and lung according to histologic type are shown in Supplementary Table 2 and analyzed below.

GATA3 expression in breast carcinomas

GATA3 was expressed in 16/17 primary carcinomas of no special type, 1/1 primary lobular carcinomas and in 17/18 metastatic carcinomas of no special type. Expression levels and combined score are shown in Table 2. Figure 1 shows representative photos of GATA3 staining in breast carcinomas. Mean expression (standard deviation-SD) levels in primary tumours were 82% (32%) in carcinomas of no special type, 78% (29%) in lobular carcinomas and 100% in mucinous carcinomas.

Data regarding ER, PR and cerbB2 expression in breast carcinomas was retrieved from patients' files. Among the 40 breast carcinomas, 14, 19 and 38 were ER, PR and cerbB2 negative. 12 carcinomas were negative for all markers (triple negative). There was no difference in the expression of the markers between primary and metastatic breast carcinomas or in regard to the histologic type.

GATA3 expression showed a significant correlation with ER expression (p=0.002, r=0.476). In addition, GATA3 levels were higher in ER-positive tumours (mean 89) vs ER-negative tumours (mean 68) (p=0.034). When taking into account the intensity of staining, ER-negative tumours had a mean combined score of 138 (SD 111) and ER-positive tumours of 241 (SD 82), the difference between the two being statistically significant (p=0.002). The two GATA3 negative tumours, were also ER (and PR and cerbB2) negative, (triple negative), whereas 12 ER negative, 17 PR negative, 36 cerbB2 negative and 10 triple negative tumours were GATA3 positive.

GATA3 expression in urinary bladder and renal pelvis tumours

GATA 3 was expressed in 16/16 primary urothelial carcinomas, in 2/2 primary small cell carcinomas and in 2/2 primary sarcomatoid carcinomas of the urinary bladder. Mean expression (standard deviation) levels in primary tumours were 92% (13%) in urothelial carcinomas, 22.5% (25%) in NECA and 85% (21%) in sarcomatoid carcinomas.

Regarding metastatic bladder tumours, expression was seen in 12/13 urothelial carcinomas and in 0/1 squamous cell carcinomas. Mean expression levels were 81% (SD 36%) for metastatic urothelial carcinomas.

In carcinomas of the renal pelvis, GATA3 was expressed in 3/3 primary, and in 2/2 metastatic urothelial carcinomas and in 1/1 primary small cell carcinomas. Mean expression levels were 60% (SD 51) for primary urothelial carcinomas and 65% (SD 49%) for metastatic tumours. Expression levels and combined score of GATA3 expression in tumours of the urinary bladder and renal pelvis are shown in Table 3.

GATA3 expression in lung carcinomas

In primary lung carcinomas, GATA3 expression was seen in 5/53 adenocarcinomas, 20/42 squamous cell carcinomas and 0/2 non-small cell carcinomas, not otherwise specified (NSCLC NOS). In metastatic lung carcinomas, GATA3 expression was seen in 4/8 adenocarcinomas, 1/2 squamous cell carcinomas, 2/2 large cell carcinomas and 0/1 neuroendocrine tumours (NET) (atypical carcinoid).

Expression levels and combined score of GATA3 expression in tumours of the lung are shown in Table 4.

GATA3 expression in other tumours

Significant (>40%) GATA3 expression was seen in one metastatic pancreatic carcinoma (extent 3, combined score 9), one metastatic salivary gland adenocarcinoma NOS (extent 3, combined score 6), one metastatic squamous cell carcinoma of the skin (extent 2, combined score 4), one primary uterine cervix serous carcinoma (extent 3, combined score 9), and one squamous cell carcinoma of the head and neck (extent 3, combined score 6). Focal staining (5-10%) was seen in five cases: two gastric adenocarcinomas, one ovarian transitional cell carcinoma, one ovarian mucinous carcinoma and one renal angiomyolipoma. Rare positive cells (<5%) were seen in four cases: two ovarian serous carcinomas, one cervical squamous cell carcinoma, and one oesophagal squamous cell carcinoma.

Sensitivity and specificity of GATA3 expression in identifying a breast/urothelial origin of a tumour

We calculated the sensitivity and specificity of GATA3 expression in identifying a breast/urothelial origin and breast/urothelial histology of a tumour in our entire cohort for various cut-offs (Tables 5 and 6). Our results showed that sensitivity and specificity were generally higher for primary tumours compared to metastatic carcinomas. Both sensitivity and specificity were higher in defining the histology (urothelial and breast-NOS/lobular, *vs* other histologies), compared to defining the primary site (urinary/bladder/pelvis/breast *vs* other sites)

in metastatic tumours. Most importantly our study shows that even though GATA3 expression is an indication of breast/urothelial origin of the tumour, high expression can be noted in other tumours and there is no single cut-off that can be used to provide confidence of the tumour's origin. The incorporation of intensity of staining into the scoring system increased sensitivity and specificity for both origin and histology in the metastatic samples.

Discussion

Previous studies have shown that GATA3 is a sensitive and specific marker for breast [28] and urothelial carcinomas [23]. However, an increasing number of studies have shown positivity in various tumours of non-urothelial, non-breast origin. Most of the studies have studied a single cut-off (i.e., <1% (28), 20%) [23] and/or did not take the intensity of staining into account. When extent and intensity were taken into account, most of the tumours of non-breast/non-urothelial origin i.e., anal and uterine squamous cell carcinoma, showed weak and/or focal staining [23].

In this study, we examined the extent and intensity of GATA3 immunohistochemical staining in breast, lung and urothelial carcinomas and a variety of other carcinomas to evaluate its utility in clinical practice in both the primary and metastatic setting. In agreement with the literature [28,29] and the current routine use of GATA3, its expression was found to be more common in breast and urothelial carcinomas, compared to carcinomas of other tissue origins.

All primary urothelial carcinomas and 93% of metastatic urothelial carcinomas expressed GATA3 in our study. In 94% of the primary tumours and 80% of the metastatic tumours expression was seen in >40% of the cells. These findings are in agreement with previous studies that have shown a non-focal (cut-offs varying the most common being >5% and >20%) staining of GATA3 in 77-99% of urothelial carcinomas [23,30-32]. Staining is more common in low-grade carcinomas [31] and in the luminal molecular subtype [33]. Similar to our results, most tumours show moderate to strong staining [23,32]. In addition, our results showed that GATA3 expression is higher in primary compared to metastatic tumours. This is in line with previous findings that focal staining is somewhat more common in metastatic urothelial carcinomas compared to primary tumours, the latter showing non-focal staining [23] and that loss of GATA3 expression is seen in 25% of urothelial carcinomas that express the marker in the primary setting [32]. In addition, a higher sensitivity of GATA3 staining has been shown in primary UC compared to cell blocks from metastatic foci [34].

Expression of GATA3 in urinary bladder tumours with a non-urothelial morphology i.e., adenocarcinoma [35] and sarcomatoid carcinoma [36] has been noted, although at a lower

frequency and with a lower extent and intensity of staining, whereas expression in small cell and squamous carcinomas is quite rare [37]. Our study did not focus on urothelial carcinoma variants and the number of tumours with such histologies that were studied was very small. However, we did find intense GATA3 staining in neuroendocrine and sarcomatoid carcinomas, supporting the notion that GATA3 can be used when evaluating bladder tumours of non-classic histology and can be very helpful in cases of such metastatic carcinomas of unknown primary to support a urothelial primary. However, a larger series with these types of carcinomas from various origins should be evaluated for more valuable results.

In breast carcinoma cases GATA3 displayed non-focal and moderate to strong immunoreaction in 94% of the primary carcinomas and 80% of metastatic tumours. One primary and one metastatic carcinoma were completely negative for the marker. Both of these tumours were triple-negative carcinomas. Expression of GATA3 in breast carcinoma varies in the literature, depending on the cut-off used, the histologic grade and the hormonal status/molecular subtype of the tumours [24,25,28,38-40]. For ER-positive tumours staining has been shown in 72-96.6% of the cases studied (24,28,38,40). Expression in metastatic carcinoma is somewhat lower [41], similar to our findings, albeit a high concordance in GATA3 expression has been shown amongst matched primary and metastatic carcinomas [38]. Expression in TBNC expression is much lower (5.7%-48%) [25,28,38,40]. However, in our study, a higher percentage of TNBC with GATA3 positivity was seen (80%). Thus, GATA3 expression remains a useful marker to determine a breast primary regardless of its molecular subtype, keeping in mind that its sensitivity may be lower in TNBC and in the metastatic setting.

GATA3 expression was seen in a minority of lung carcinomas cases in our series. Expression was more common in squamous cell carcinomas compared to adenocarcinomas. Focal staining, mostly faint, was seen in 5.6% of the primary lung adenocarcinomas and 35% of the primary squamous cell carcinomas. More extensive and intense staining was seen in 3.7% of the primary lung adenocarcinomas and 12% of the primary lung squamous cell carcinomas. Previous studies have shown a null phenotype [15,33] or rare (1-8% of adenocarcinomas and 6-23% of SqCC) [38,41-44] GATA3 staining in NSCLC. The pattern of staining is frequently not adequately described in these studies but is usually focal and of low intensity. Importantly our study adds to these findings that i) the number of NSCLC cases staining positive for GATA3 is higher than previously reported, especially amongst the SqCC, and ii) even though staining of these cases is usually weak and focal, extensive and intense staining may, albeit rarely, be seen. In these cases, attention to morphology (i.e., features of squamous cell carcinoma), evaluation of other

markers (TTF1, ER), clinical history and radiologic correlation are important for the correct diagnosis to be rendered.

Perhaps the most important finding of our study was that intense and non-focal GATA3 expression was seen in a few cases of non-breast/non urothelial origin (one metastatic pancreatic carcinoma, one metastatic salivary gland adenocarcinoma NOS, one metastatic squamous cell carcinoma of the skin, one primary uterine cervix serous carcinoma, and one squamous cell carcinoma of the head and neck). This is an important finding, rarely highlighted in previous studies, but not uncommonly seen in routine practice and confirmed in our study that needs to be taken into account when evaluating this marker in the diagnostic setting. This is particularly important in metastatic tumours of unknown origin where immunohistochemistry is used to determine the primary site of the tumour Expression in squamous cell carcinoma of various origins and especially the skin was not surprising as it has been reported before [43]. The strong GATA3 expression in skin SqCC is probably correlated with its expression in the normal epidermis [43] a finding also noted in our cases.

Similarly, expression in salivary gland and pancreatic ductal adenocarcinomas has been seen in 43% and 37% of the cases, with the number of positive cells varying from 10 to 100%. Our study confirms these findings and highlights the pancreas and the salivary gland as potential origins of GATA3-positive metastatic adenocarcinomas.

The best cutoff for GATA3 positivity remains to be determined. A combined score of 2 (more than 40% positive cells, or any positive cells with at least moderate intensity) seems an acceptable cutoff value based on our results with a 78.4 sensitivity and 84.9 specificity in determining the site of origin, and 80.5 sensitivity and 85.3 specificity in determining the classic breast and urothelial histologies in the metastatic setting. However, our study highlights the fact that there is no ideal cut-off for positivity for GATA3 staining as increasing the cut-off in either the extent or the intensity of staining increases specificity but decreases sensitivity. In addition, sensitivity and specificity were lower for the metastatic tumours compared to the primary carcinomas and sensitivity was lower and specificity higher when non-classic histologies of breast and urothelial origin were included.

Conclusions

Our study shows that although GATA3 staining is very helpful in everyday practice in determining breast/urothelial origin of carcinomas there are two caveats in its use: the first is that non-classical histologies of urothelial carcinomas and TNBC may be negative for the

marker and secondly carcinomas of various origins may show (although rarely) intense positivity.

References

- 1. Tremblay M, Sanchez-Ferras O, Bouchard M. GATA transcription factors in development and disease. Development 2018;145:dev164384.
- 2. Eeckhoute J, Keeton EK, Lupien M, et al. Positive cross-regulatory loop ties GATA-3 to estrogen receptor α expression in breast cancer. Cancer Res 2007;67:6477-83.
- 3. Tanaka H, Takizawa Y, Takaku M, et al. Interaction of the pioneer transcription factor GATA3 with nucleosomes. Nat Commun 2020;11:4136.
- 4. Huilgol D, Venkataramani P, Nandi S, Bhattacharjee S. Transcription factors that govern development and disease: An Achilles heel in cancer. Genes (Basel) 2019;10:794.
- 5. Zaidan N, Ottersbach K. The multi-faceted role of Gata3 in developmental haematopoiesis. Open Biol 2018;8:180152.
- 6. Asselin-Labat ML, Sutherland KD, Barker H, et al. Gata-3 is an essential regulator of mammary-gland morphogenesis and luminal-cell differentiation. Nat Cell Biol 2007;9:201-9.
- 7. Kouros-Mehr H, Slorach EM, Sternlicht MD, Werb Z. GATA-3 maintains the differentiation of the luminal cell fate in the mammary gland. Cell 2006;127:1041-55.
- 8. Grote D, Boualia SK, Souabni A, et al. Gata3 acts downstream of β -catenin signaling to prevent ectopic metanephric kidney induction. PLoS Genet 2008;4:e1000316.
- 9. Chia I, Grote D, Marcotte M, et al. Nephric duct insertion is a crucial step in urinary tract maturation that is regulated by a Gata3-Raldh2-Ret molecular network in mice. Development 2011;138:2089-97.
- 10. Van Esch H, Groenen P, Nesbit MA, et al. GATA3 haplo-insufficiency causes human HDR syndrome. Nature 2000;406:419-22.
- 11. Rodrigues NP, Janzen V, Forkert R, et al. Haploinsufficiency of GATA-2 perturbs adult hematopoietic stem-cell homeostasis. Blood 2005;106:477-84.
- 12. Qian L, Bodmer R. Partial loss of GATA factor Pannier impairs adult heart function in Drosophila. Hum Mol Genet 2009;18:3153-63.
- 13. Tsarovina K, Reiff T, Stubbusch J, et al. The Gata3 transcription factor is required for the survival of embryonic and adult sympathetic neurons. J Neurosci 2010;30:10833-43.
- 14. Frelin C, Herrington R, Janmohamed S, et al. GATA-3 regulates the self-renewal of long-term hematopoietic stem cells. Nat Immunol 2013;14:1037-44.
- 15. Usary J, Llaca V, Karaca G, et al. Mutation of GATA3 in human breast tumors. Oncogene 2004;23:7669-78.
- 16. Takaku M, Grimm SA, De Kumar B, et al. Cancer-specific mutation of GATA3 disrupts the transcriptional regulatory network governed by Estrogen Receptor alpha, FOXA1 and GATA3. Nucleic Acids Res 2020;48:4756-68.
- 17. Emmanuel N, Lofgren KA, Peterson EA, et al. Mutant GATA3 actively promotes the growth of normal and malignant mammary cells. Anticancer Res 2018;38:4435-41.

- 18. Li Y, Ishiguro H, Kawahara T, et al. GATA3 in the urinary bladder: suppression of neoplastic transformation and down-regulation by androgens. Am J Cancer Res 2014;4:461-73.
- 19. Li Y, Ishiguro H, Kawahara T, et al. Loss of GATA3 in bladder cancer promotes cell migration and invasion. Cancer Biol Ther 2014;15:428-35.
- 20. Lin MC, Lin JJ, Hsu CL, et al. GATA3 interacts with and stabilizes HIF-1 α to enhance cancer cell invasiveness. Oncogene 2017;36:4243-52.
- 21. Pezzuto A, Perrone G, Orlando N, et al. A close relationship between HIF-1 α expression and bone metastases in advanced NSCLC, a retrospective analysis. Oncotarget 2019;10:7071-9.
- 22. Zhu Z, Shen H, Xu J, et al. GATA3 mediates doxorubicin resistance by inhibiting CYB5R2-catalyzed iron reduction in breast cancer cells. Drug Resistance Updates 2023;69:100974.
- 23. Chang A, Amin A, Gabrielson E, et al. Utility of GATA3 immunohistochemistry in differentiating urothelial carcinoma from prostate adenocarcinoma and squamous cell carcinomas of the uterine cervix, anus, and lung. Am J Surg Pathol 2012;36:1472-6.
- 24. Yang M, Nonaka D. A study of immunohistochemical differential expression in pulmonary and mammary carcinomas. Mod Pathol 2010;23:654-61.
- 25. Byrne DJ, Deb S, Takano EA, Fox SB. GATA3 expression in triple-negative breast cancers. Histopathology 2017;71:63-71.
- 26. Querzoli P, Pedriali M, Rinaldi R, et al. GATA3 as an adjunct prognostic factor in breast cancer patients with less aggressive disease: a study with a review of the literature. Diagnostics 2021;11:604.
- 27. Grypari IM, Logotheti S, Zolota V, et al. The protein arginine methyltransferases (PRMTs) PRMT1 and CARM1 as candidate epigenetic drivers in prostate cancer progression. Medicine (Baltimore) 2021;100:e27094.
- 28. Davis DG, Siddiqui MT, Oprea-Ilies G, et al. GATA-3 and FOXA1 expression is useful to differentiate breast carcinoma from other carcinomas. Hum Pathol 2016;47:26-31.
- 29. Yang M, Nonaka D. A study of immunohistochemical differential expression in pulmonary and mammary carcinomas. Mod Pathol 2010;23:654-61.
- 30. Mohammed KH, Siddiqui MT, Cohen C. GATA3 immunohistochemical expression in invasive urothelial carcinoma. Urol Oncol 2016;34:432.e9-432.e13.
- 31. Hoang LL, Tacha D, Bremer RE, et al. Uroplakin II (UPII), GATA3, and p40 are highly sensitive markers for the differential diagnosis of invasive urothelial carcinoma. Appl Immunohistochem Mol Morphol 2015;23:711-6.
- 32. Leivo MZ, Elson PJ, Tacha DE, et al. A combination of p40, GATA-3 and uroplakin II shows utility in the diagnosis and prognosis of muscle-invasive urothelial carcinoma. Pathology 2016;48:543-9.
- 33. Dadhania V, Zhang M, Zhang L, et al. Meta-analysis of the luminal and basal subtypes of bladder cancer and the identification of signature immunohistochemical markers for clinical use. EBioMedicine 2016;12:105-17.
- 34. Brandler TC, Aziz MS, Rosen LM, et al. Usefulness of GATA3 and p40 immunostains in the diagnosis of metastatic urothelial carcinoma in cytology specimens. Cancer Cytopathol 2014;122:468-73.
- 35. Ellis CL, Chang AG, Cimino-Mathews A, et al. GATA-3 immunohistochemistry in the differential diagnosis of adenocarcinoma of the urinary bladder. Am J Surgl Pathol 2013;37:1756-60.

- 36. Fatima N, Osunkoya AO. GATA3 expression in sarcomatoid urothelial carcinoma of the bladder. Hum Pathol 2014;45:1625-9.
- 37. Liang Y, Heitzman J, Kamat AM, et al. Differential expression of GATA-3 in urothelial carcinoma variants. Hum Pathol 2014;45:1466-72.
- 38. Ni YB, Tsang JYS, Shao MM, et al. GATA-3 is superior to GCDFP-15 and mammaglobin to identify primary and metastatic breast cancer. Breast Cancer Res Treat 2018;169:25-32.
- 39. Querzoli P, Pedriali M, Rinaldi R, et al GATA3 as an adjunct prognostic factor in breast cancer patients with less aggressive disease: A study with a review of the literature. Diagnostics 2021;11:604.
- 40. Cakir A, Isik Gonul I, Ekinci O, et al GATA3 expression and its relationship with clinicopathological parameters in invasive breast carcinomas. Pathol Res Pract 2017;213:227-34.
- 41. Kawaguchi KR, Lu FI, Kaplan R, et al. In search of the ideal immunopanel to distinguish metastatic mammary carcinoma from primary lung carcinoma. Appl Immunohistochem Mol Morphol 2014;22:266-74.
- 42. Kriegsmann K, Zgorzelski C, Muley T, et al. Immunohistological expression of oestrogen receptor, progesterone receptor, mammaglobin, human epidermal growth factor receptor 2 and GATA-binding protein 3 in non-small-cell lung cancer. Histopathology 2020;77:900-14.
- 43. Miettinen M, McCue PA, Sarlomo-Rikala M, et al. GATA3 A multispecific but potentiall useful marker in surgical pathology-A systematic analysis of 2500 epithelial and non-epithelial tumors. Ame J Surg Pathol 2014;38:13-22.
- 44. Gruver AM, Amin MB, Luthringer DJ, et al. Selective immunohistochemical markers to distinguish between metastatic high-grade urothelial carcinoma and primary poorly differentiated invasive squamous cell carcinoma of the lung. Arch Pathol Lab Med 2012;136:1339-46.

										p-value
GATA3	Extent	0	1	2	3	Total				
Primary	Breast/bladder/pelvis	1	3	6	33	43				< 0.001
	Other sites	90	24	6	2	122				
Metastatic	Breast/bladder/pelvis	3	5	4	25	37				< 0.001
	Other sites	20	7	2	4	33				
	Combined score	0	1	2	3	4	6	9	Total	
Primary	Breast/bladder/pelvis	1	1	5	2	1	13	20	43	< 0.001
	Other sites	90	19	8	0	3	1	1	122	
Metastatic	Breast/bladder/pelvis	3	3	2	0	3	10	16	37	< 0.001
	Other sites	20	5	3	0	1	2	2	33	

Table 1. GATA3 expression in carcinomas of breast/bladder/pelvis vs other sites.

Table 2. GATA3 expression in breast carcinomas

GATA3	EXTENT	0	1	2	3	Total			
	Carcinoma no special type	1	0	1	15	16			
Primary	Lobular	0	0	0	1	2			
	Mucinous carcinoma	0	0	0	1	1			
Metastatic	Carcinoma no special type	1	3	2	12	18			
Wetustatie	Lobular	0	0	2	1	3			
	Combined score	0	1	2	3	4	6	9	Total
	Carcinoma no special type	0	0	1	2	0	3	10	16
Primary	Lobular	1	0	0	0	0	0	1	2
	Mucinous carcinoma	0	0	0	0	0	0	1	1
Metastatic	Carcinoma no special type	1	2	1	0	2	6	6	18
	Lobular	0	0	0	0	1	1	1	3

GATA3	Extent	0	1	2	3	Total			
	Urothelial carcinoma	0	1	3	15	19			
Primary	NECA	0	2	1	0	3			
	Sarcomatoid carcinoma	0	0	1	1	2			
Metastatic	Urothelial carcinoma	1	2	0	12	15			
Wietastatie	Squamous cell carcinoma	1	0	0	0	1			
	Combined score	0	1	2	3	4	6	9	Total
	Urothelial carcinoma	0	1	1	0	1	9	7	19
Primary	NECA	0	0	2	0	0	1	0	3
	Sarcomatoid carcinoma	0	0	1	0	0	0	1	2
Metastatic	Urothelial carcinoma	1	1	1	0	0	3	9	15
wiciastatic	Squamous cell carcinoma	1	0	0	1 12 0 3 0 0 0 0	0	0	0	1

Table 3. GATA3 expression in carcinomas of urothelial origin (urinary bladder and renal pelvis).

GATA3	Extent	0	1	2	3	Total			
	Adenocarcinoma	48	3	2	0	53			
Primary	Squamous cell carcinoma	22	15	4	1	42			
	NSCLC, NOS	2	0	0	0	2			
Metastatic	Adenocarcinoma	4	2	1	1	8			
Wietastatie	Squamous cell carcinoma	1	1	0	0	2			
	Large cell carcinoma	1	1	0	0	2			
	NET	1	0	0	0	1			
	Combined score	0	1	2	3	4	6	9	Total
	Adenocarcinoma	48	2	3	0	0	0	0	53
Primary	Squamous cell carcinoma	22	11	5	0	3	1	0	42
	Undifferentiated carcinoma	2	0	0	0	0	0	0	2
	Adenocarcinoma	4	0	3	0	0	0	1	8
Metastatic	Squamous cell carcinoma	1	1	0	0	0	0	0	2
	Undifferentiated carcinoma	1	1	0	0	0	0	0	2
	NET	1	0	0	0	0	0	0	1

Table 4. GATA3 expression in carcinomas of the lung.

Table 5. Sensitivity and specificity of GATA3 expression for urinary bladder/renal pelvis/breast origin in the whole cohort.

	Primary	<i>tumours</i>	Metastati	c tumours
Cut-off	Sensitivity	Specificity	Sensitivity	Specificity
0	97.6	73.2	91.9	60.6
1	92.9	93.5	78.4	81.8
2	78.6	98.4	67.6	87.8
1	95.2	88.6	83.8	75.6
2	85.7	95.9	78.4	84.9
3	80.9	95.9	78.4	84.9
4	78.6	98.4	70.3	87.9

	Primary	tumours	Metastati	c tumours
Cut-off	Sensitivity	Specificity	Sensitivity	Specificity
0	97.4	71.6	94.4	61.8
1	94.7	91.3	80.6	82.3
2	84.2	97.6	69.4	88.2
1	94.7	85.8	86.1	76.5
2	89.5	94.5	80.5	85.3
3	84.2	94.5	80.5	85.3
4	81.6	96.9	76.5	88.2

Table 6. Sensitivity and specificity of GATA3 expression for urothelial/breast histology in the whole cohort.

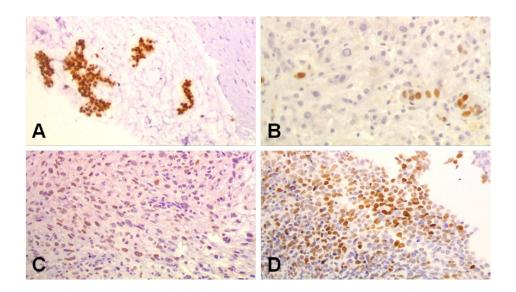

Figure 1. GATA3 expression in urothelial and breast carcinomas A. High expression in a case of invasive mucinous breast carcinoma. B. Triple negative breast carcinoma of no special type with null GATA3. Trapped non-neoplastic lobules serve as an internal positive control. C. High expression in sarcomatoid urothelial carcinoma D. GATA3 is highly expressed in this neuroendocrine (small cell) carcinoma of the bladder (original magnification X200).

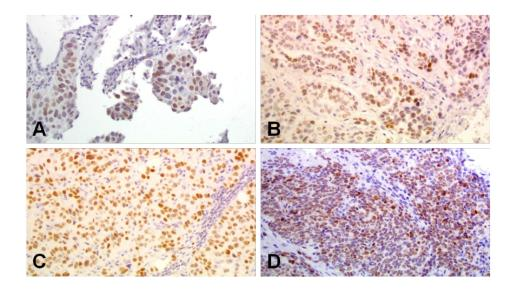

Figure 2. GATA3 expression in carcinomas of non-urothelial/non-breast origin A. High expression in squamous cell carcinoma of the lung. B. Moderate to intense expression in a lung adenocarcinoma C. High expression in a lymph node metastatic pancreatic carcinoma E. High expression in a lymph node metastatic squamous cell carcinoma of the head and neck (original magnification X200).