



Monaldi Archives for Chest Disease

elSSN 2532-5264

https://www.monaldi-archives.org/

Publisher's Disclaimer. E-publishing ahead of print is increasingly important for the rapid dissemination of science. The *Early Access* service lets users access peer-reviewed articles well before print / regular issue publication, significantly reducing the time it takes for critical findings to reach the research community.

These articles are searchable and citable by their DOI (Digital Object Identifier).

The **Monaldi Archives for Chest Disease** is, therefore, e-publishing PDF files of an early version of manuscripts that have undergone a regular peer review and have been accepted for publication, but have not been through the typesetting, pagination and proofreading processes, which may lead to differences between this version and the final one.

The final version of the manuscript will then appear in a regular issue of the journal.

E-publishing of this PDF file has been approved by the authors.

All legal disclaimers applicable to the journal apply to this production process as well.

Monaldi Arch Chest Dis 2023 [Online ahead of print]

To cite this Article: Mallik S, Datta A, Mohapatra D. **Paraskeletal plasmacytoma presenting as a chest wall mass.** *Monaldi Arch Chest Dis* doi: 10.4081/monaldi.2023.2637

> ©The Author(s), 2023 *Licensee* PAGEPress, Italy

Note: The publisher is not responsible for the content or functionality of any supporting information supplied by the authors. Any queries should be directed to the corresponding author for the article.

All claims expressed in this article are solely those of the authors and do not necessarily represent those of their affiliated organizations, or those of the publisher, the editors and the reviewers. Any product that may be evaluated in this article or claim that may be made by its manufacturer is not guaranteed or endorsed by the publisher.



Paraskeletal plasmacytoma presenting as a chest wall mass

Sonali Mallik, Ananda Datta, Debahuti Mohapatra

Department of Pulmonary Medicine, Institute of Medical Sciences and Sum Hospital, Bhubaneswar, Odisha, India

Corresponding author: Ananda Datta, Department of Pulmonary Medicine, Institute of Medical Sciences and Sum Hospital, Bhubaneswar, Odisha, India. Tel. +91.8290362681. E-mail: 19.ananda.88@gmail.com

Authors' Contribution:

Sonali Mallik - conception and design, drafting the article, final approval of the version to be published, agreement to be accountable for all aspects of the work Ananda Datta- conception and design, drafting the article, final approval of the version to be published, agreement to be accountable for all aspects of the work Debahuti Mohapatra- analysis and interpretation of data, revising it critically for important intellectual content, final approval of the version to be published, agreement to be accountable for all aspects of the work

Competing interest: Nil

Funding: Nil.

Availability of data and materials: All data underlying the findings are fully available. Ethics approval and consent to participate: No ethical committee approval was required for this case report by the Department, because this article does not contain any studies with human participants or animals. Informed consent was obtained from the patient included in this study.

Consent for publication: The patient gave his written consent to use his personal data for the publication of this case report and any accompanying images.

Abstract

Extramedullary involvement in multiple myeloma is uncommon. It can present as a plasma cell mass in the soft tissue surrounding the bony structures through direct extension or in various other organs via hematogenous spread. Here, we report a case of paraskeletal plasmacytoma that manifested as a chest wall mass in a 60-year-old man.

Key words: Multiple myeloma, plasmacytoma, paraskeletal plasmacytoma, chest wall mass.

Introduction

Multiple myeloma (MM) is a hematological malignancy characterized by clonal proliferation of plasma cells. It constitutes about 1% of all malignant tumors and 10% of all hematological malignancies. The plasma cells primarily proliferate in the bone marrow and produce monoclonal immunoglobulin [1,2]. Infrequently, the clonal plasma cells escape the marrow and continue to grow within soft tissues and various organ systems. The resultant plasma cell tumors that thrive outside the bone marrow microenvironment are known as extramedullary plasmacytomas [3]). They may be present in seven percent of cases with MM at initial diagnosis and may subsequently develop during the disease course in additional 6% cases [4]. We report a case of multiple myeloma with extramedullary plasmacytoma that presented as a chest wall mass.

Case Report

A 60-year-old non-smoker man presented with complaints of right-sided chest pain for two months. The pain was dull aching in nature and localized to the right anterior chest wall without any radiation or referral. Also, he developed a localized swelling over the same region in the right chest wall for one month. The swelling was insidious in onset and gradually progressive in size. He also complained of generalized weakness, body ache, anorexia, and loss of weight. There was no history of fever, breathlessness, and hemoptysis. He was a farmer by occupation. On physical examination, his pulse was

119 beats/min and respiratory rate was 18/min with oxygen saturation of 97% at room air. Pallor was present. There was no peripheral lymphadenopathy. A localized swelling was present over the right mammary region measuring approximately 12cm x 10cm. It was smooth, hard, tender, and fixed to the underlying structure. The margin of the swelling was ill-defined and the overlying skin was normal. Chest auscultation revealed normal vesicular breath sound in both lung fields. Laboratory investigations were as follows: hemoglobin 8.7 gm/dl, total leucocyte counts 9.7 x 103/µL, platelet count 144 x 103/ μ L, erythrocyte sedimentation rate 140 mm/hour, urea 57 mg/dL, creatinine 2.89 mg/dL and serum lactate dehydrogenase 678 IU/L. Serum total protein level was 10.2 gm/dL with serum albumin and globulin level 2.5 gm/dL and 7.7 gm/dL, respectively. So, the albumin-to-globulin ratio was inverted. Hepatitis B surface antigen, anti-hepatitis C virus antibody, and antibody against human immunodeficiency virus were nonreactive. Routine and microscopic examinations of urine were normal. The chest radiograph showed homogenous opacity in the right mid and lower zones (Figure 1). Contrast-enhanced computed tomography (CECT) of the thorax showed a homogenously enhancing soft tissue density lesion measuring 8.7 cm x 6.1 cm in the right anterior chest wall extending from third to fifth intercostal spaces along with pathological fracture in the anterior aspect of the right fifth rib. Also, there were multiple lytic areas in the sternum, clavicles, scapulae, ribs, and proximal humeri (Figure 2). Ultrasound-guided core needle biopsy was performed from the mass lesion. Histopathology revealed the presence of neoplastic plasma cells containing immature chromatin and atypical mitosis. Few plasma cells were binucleated. The cells were arranged in nests and sheets intervened by blood vessels. These findings were suggestive of plasmacytoma (Figure 3). X-ray of the skull revealed the presence of multiple punched-out lesions. Fluoro-deoxyglucose positron emission tomography (FDG PET) scan showed diffuse hypermetabolism in the entire visualized bone marrow with extensive lytic lesions in the skull bones, bilateral humeri, clavicles, sternum, multiple ribs, few cervical vertebrae, pelvic bones, sacrum, and bilateral femora. A hypermetabolic enhancing irregular soft tissue mass was seen in the right anterior chest wall involving the third to fifth intercostal spaces and lytic cortical involvement of the fourth and fifth ribs suggesting extramedullary metastatic disease. Serum protein electrophoresis showed an M spike in the gamma region, while immunofixation showed distinct bands in immunoglobulin G (IgG) and kappa light chain

suggesting monoclonal gammopathy. Serum beta 2 microglobulin level was 10800 ng/mL (normal range: 700-1800 ng/mL). Bone marrow biopsy showed the presence of more than 60% plasma cells. The cytogenetic study by fluorescent *in situ* hybridization revealed monosomy 13q(RB1). A diagnosis of multiple myeloma with extramedullary plasmacytoma was made. The patient was in stage 3 according to the international staging system. He was initiated on chemotherapy with a triplet regimen consisting of bortezomib, lenalidomide, and dexamethasone (VRd). Unfortunately, after receiving the first cycle of chemotherapy, the patient succumbed to the disease.

Discussion

The development of extramedullary disease (EMD) in MM can occur either due to direct growth from bony lesions or hematogenous dissemination of clonal plasma cells. Paraskeletal plasmacytomas are formed in the surrounding soft tissues of the skeletal lesions due to disruption of cortical bone. In the case of hematogenous dissemination of tumor cells, the plasmacytomas grow in organs or soft tissue without any contact with bones. (3) However, some authors suggested that paraskeletal plasmacytomas should be considered a distinct form of MM rather than a subtype of EMD. The rationale for this distinction is that plasma cells in paraskeletal plasmacytomas may belong to the same "biological compartment" as the bone and have similar morphological phenotype; whereas plasma cells that metastasize to a distant site carry different biological characteristics with immature plasmablastic morphology. On the other hand, solitary plasmacytoma is a distinct entity that presents as a soft tissue mass with no or minimal bone marrow plasmacytosis. So, it should not be considered as EMD [5,6].

Extramedullary involvement can be present at initial diagnosis as well as can happen during relapse of MM. Paraskeletal plasmacytomas are more common than EMD. The incidence of PS plasmacytomas ranges from 7% to 34.4% at diagnosis and it remains almost similar at relapse. But the rate of EMD is reported to be 1.7% to 4.5% at diagnosis and it doubles at relapse of the disease. The paraskeletal plasmacytomas are commonly seen in relation to the skull, vertebrae, ribs, sternum, and pelvis; whereas EMD is seen involving subcutaneous tissue, skin, liver, breast, kidney, pleura, lymph nodes, and central nervous system [7]. Plasmacytomas may be present as palpable masses. Imaging techniques are required for the detection and characterization of lesions. Magnetic resonance imaging can assess the extent of soft-tissue involvement. It can be useful in differentiating paraskeletal plasmacytomas from EMD [8]. FDG-PET is the most useful imaging technique in MM with soft tissue involvement having sensitivity and specificity of 96% and 78% respectively. Thus, for the detection of PS or EMD, whole-body PET/CT remains the imaging technique of choice [9]. A histopathological diagnosis of plasma cell neoplasm is established when the plasma cells show cytologic atypia. However, if the cells exhibit mature cellular features, the possibility of an extranodal marginal B-cell lymphoma with extensive plasmacytic differentiation should be considered. In such instances, further work-up including flow cytometry, protein electrophoresis with immunofixation, and bone marrow evaluation is required [10].

According to the available literature on extramedullary involvement of chest wall in MM, the most common clinical features include chest pain and localized swellings in the chest wall. The CT scan of the thorax usually reveals soft tissue density lesions that may involve the ribs. The confirmatory diagnosis of plasmacytoma is made based on fine needle aspiration, image-guided biopsy or incisional biopsy of the mass [11-14].

The treatment approach for newly diagnosed multiple myeloma is based on eligibility for autologous stem cell transplantation (ASCT) and risk stratification of the patient. Although several chemotherapeutic regimens have shown favorable outcomes, the current standard options are bortezomib-lenalidomide-dexamethasone (VRd) and daratumumab-lenalidomide-dexamethasone (Drd) [15]. In patients with PS involvement not immediately proceeding to ASCT, the treatment of choice may be the VRd regimen or daratumumab-bortezomib-melphalan-prednisone (Dara-VMP) regimen. In the case of EMD, transplant-ineligible patients are managed with VMP or VRd regimen. The addition of daratumumab has been shown to improve the efficacy of the regimens. Local radiation therapy should be administered in bulky plasmacytomas, in the lesions causing compressive myelopathy and persistent local disease after systemic therapy [7].

Soft-tissue involvement in MM is associated with significantly shorter progression-free survival (PFS) and overall survival [4]. In the relapse setting, the development of

plasmacytoma indicates a poorer prognosis [16]. However, the median survival is better in PS plasmacytomas compared to EMD (3.5 *vs* 1.8 years) [17].

Conclusions

Extramedullary plasmacytoma is an uncommon presentation of MM and also a rare cause of chest wall mass. The presence of extramedullary plasmacytoma bears poor outcome. Further PS should be differentiated from EMD because of further prognostic implications.

References

- van de Donk NWCJ, Pawlyn C, Yong KL. Multiple myeloma. Lancet 2021;397:410-27.
- 2. Rajkumar SV. Multiple myeloma: 2022 update on diagnosis, risk stratification, and management. Am J Hematol 2022;97:1086-107.
- 3. Jagosky MH, Usmani SZ. Extramedullary disease in multiple myeloma. Curr Hematol Malig Rep 2020;15:62-71.
- 4. Varettoni M, Corso A, Pica G, et al. Incidence, presenting features and outcome of extramedullary disease in multiple myeloma: a longitudinal study on 1003 consecutive patients. Ann Oncol 2010;21:325-30.
- 5. Weinstock M, Ghobrial IM. Extramedullary multiple myeloma. Leuk Lymphoma 2013;54:1135-41.
- 6. Bladé J, Beksac M, Caers J, et al. Extramedullary disease in multiple myeloma: a systematic literature review. Blood Cancer J 2022;12:45.
- Rosiñol L, Beksac M, Zamagni E, et al. Expert review on soft-tissue plasmacytomas in multiple myeloma: definition, disease assessment and treatment considerations. Br J Haematol 2021;194:496-507.
- 8. Dimopoulos MA, Hillengass J, Usmani S, et al. Role of magnetic resonance imaging in the management of patients with multiple myeloma: a consensus statement. J Clin Oncol 2015;33:657-64.
- 9. Lu YY, Chen JH, Lin WY, et al. FDG-PET or PET/CT for detecting intramedullary and extramedullary lesions in multiple myeloma: a systematic review and metaanalysis. Clin Nucl Med 2012;37:833–7.
- 10. Hussong JW, Perkins SL, Schnitzer B, et al. Extramedullary plasmacytoma. A form of marginal zone cell lymphoma? Am J Clin Pathol 1999;111:111-6.
- 11. Saha R, Bhattacharya A, Deb J, et al. Multiple myeloma presenting as thoracic plasmacytoma two rare cases. Egypt J Chest Dis Tuberc 2014;63:267–71.

- 12. Lok R, Golovyan D, Smith J. Multiple myeloma causing interstitial pulmonary infiltrates and soft-tissue plasmacytoma. Respir Med Case Rep 2018;24:155-7.
- 13. Yuan H, Lei H, Gu P, Ma L, Qiu L. A rare case of extramedullary multiple myeloma presenting as masses on the breast and chest wall complicated with Sjogren's syndrome. Int J Gen Med 2021;14:51-5. doi:
- 14. Tazi I, Nafil H, Mahmal L. Chest wall tumor at relapse of multiple myeloma. Afr Health Sci 2013;13:160-1.
- 15. 15. Rajkumar SV. Multiple myeloma: 2022 update on diagnosis, risk stratification, and management. Am J Hematol 2022;97:1086-107.
- 16. Pour L, Sevcikova S, Greslikova H, et al. Soft-tissue extramedullary multiple myeloma prognosis is significantly worse in comparison to bone-related extramedullary relapse. Haematologica 2014;99:360–4.
- 17. Beksac M, Seval GC, Kanellias N, et al. A real world multicenter retrospective study on extramedullary disease from Balkan Myeloma Study Group and Barcelona University: analysis of parameters that improve outcome. Haematologica 2020;105:201-8. Erratum in: Haematologica 2021;106:1228.

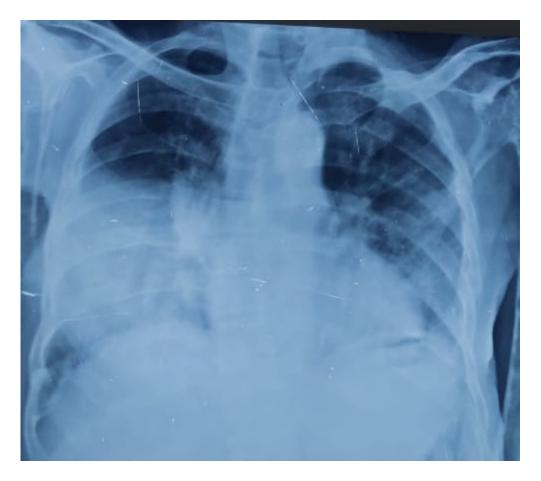

Figure 1. Chest radiograph showing homogenous opacity involving right mid and lower zones.

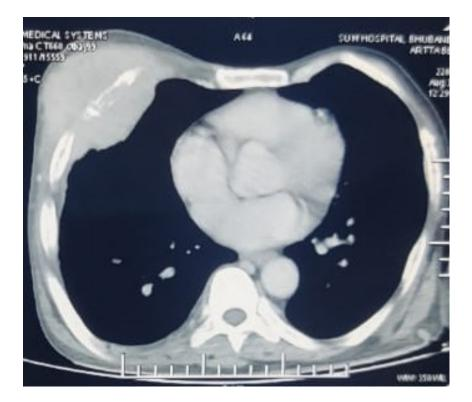

Figure 2. CECT of the thorax (axial image) showing a homogenously enhancing soft tissue density lesion measuring 8.7 cm x 6.1 cm in the right anterior chest wall along with pathological fracture in the anterior aspect of the fifth rib.

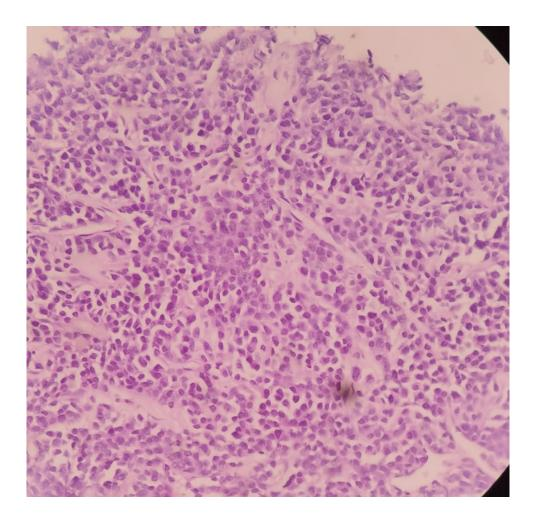

Figure 3. Haematoxylin & eosin stained biopsy specimen from chest wall mass revealing the presence of neoplastic plasma cells having immature chromatin and atypical mitosis. Few plasma cells are binucleated. The cells arranged in nests and sheets intervened by blood vessels (original magnification × 400).